# CASE REPORT



**Open Access** 

# Dolosigranulum pigrum keratitis: a three-case series

Magali Sampo<sup>1</sup>, Oaufeh Ghazouani<sup>2</sup>, Dominique Cadiou<sup>3</sup>, Elodie Trichet<sup>1</sup>, Louis Hoffart<sup>1</sup> and Michel Drancourt<sup>2\*</sup>

# Abstract

**Background:** *Dolosigranulum pigrum* is a commensal inhabitant of the upper respiratory tract suspected to be responsible for ocular infections but no well-described case of *D. pigrum* corneal infection has been reported. Herein culture and PCR-sequencing-based investigations of corneal scraping specimens confirmed *D. pigrum* keratitis in three patients.

**Case presentation:** Three elderly patients presented with unilateral keratitis. None was a corneal-contact lens wearer, one had previous cataract surgery and another suffered rheumatoid arthritis sicca syndrome. Culturing the corneal scraping specimen was positive for two cases and PCR-sequencing of bacterial 16S rDNA in the presence of negative controls identified *D. pigrum* in three cases. The two *D. pigrum* isolates were in-vitro susceptible to penicillin G, amoxicillin, doxycycline, rifampicin and gentamicin. In all cases, surgical treatment of corneal thinning was necessary, but corneal perforation occurred in two cases despite intensive antimicrobial treatment with ticarcillin, gentamicin and vancomycin or levofloxacin eye drops leading to enucleation in one case.

**Conclusions:** *D. pigrum* is the likely cause of corneal infection in three patients, with effective antibiotic treatment in two patients.

Keywords: Dolosigranulum pigrum, Keratitis, Keratitis kit

# Background

*Dolosigranulum pigrum*, an unusual facultatively anaerobic Gram-positive organism [1] which is part of the oral flora [2], has been rarely implicated as an agent of pneumonia [3,4] including lung infection in cystic fibrosis patients [5], septicaemia [4], cholecystitis [6] and synovitis [7]. While *D. pigrum* has been isolated from the ocular surface [8], no well-described case of *D. pigrum* corneal infection has been described. We herein report three cases of *D. pigrum* keratitis.

# **Case presentation**

# Case 1

A 78-year-old female patient presented to our ophthalmology department in September 2007 for a painful right eye. There was no history of associated diseases in medical records. Slit lamp examination found conjunctival hyperaemia associated with a central corneal whitish infiltrate

\* Correspondence: Michel.Drancourt@univmed.fr

<sup>2</sup>Bacteriology department, Pôle des Maladies Infectieuses, Assistance Publique – Hôpitaux de Marseille and Unité de Recherche sur les Maladies Infectieuses et Tropicales Emergentes (URMITE), UMR CNRS 7278, IRD 198, INSERM 1095, Faculté de médecine, Marseille, France Full list of author information is available at the end of the article At first examination, a corneal swab and a corneal scraping was made as part as a "keratitis kit" (Figure 1) and remained sterile after 10-day incubation at 37°C on 5% sheep-blood agar. In the meantime, additional microbiological analyses including fungal culture and the molecular detection of amoeba, mycobacteria and herpes



© 2013 Sampo et al; licensee BioMed Central Ltd. This is an Open Access article distributed under the terms of the Creative Commons Attribution License (http://creativecommons.org/licenses/by/2.0), which permits unrestricted use, distribution, and reproduction in any medium, provided the original work is properly cited.

<sup>(</sup>Figure 1). The patient had been given topical norfloxacin 3 mg/mL QID prior to admission in our department. As herpetic keratitis was suspected, the patient was treated with 3 g/day oral valacyclovir but the corneal ulcer progressively increased in depth. Despite further intensive treatment by topical antibiotics (levofloxacin 5 mg/mL, gentamicin 14 mg/mL and vancomycin 50 mg/mL eye drops hourly), a corneal paracentral perforation occurred. Fungal keratitis was then clinically suspected and the patient was treated with local amphotericine B 2 mg/mL and oral itraconazole, 200 mg/day. Surgical treatment by Gore-tex patch suturing and a further amniotic membrane graft was done to close the corneal perforation. The patient was then treated by 500 mg/day oral levofloxacin and topical dexamethasone 1 mg/mL without any success. Then a choroidal detachment related to ocular hypotonia led to total visual loss. An evisceration was performed 3 months later related to chronic ocular pain.

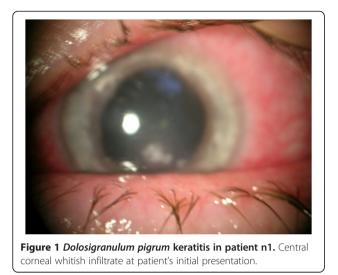

simplex virus (based on the 18S rDNA, *rpo*B and DNA polymerase genes, respectively) were negative. Ten days after initial examination, the corneal scraping however tested positive for 16S rDNA in the presence of negative controls and sequencing the 16S rDNA PCR product yielded 982/990 bases (99%) and 881/881 bases (100%) sequence similarity with the homologous sequence of *D. pigrum* reference strain (GenBank X70907) and with *D. pigrum* clone 6113702 (GenBank EF517957.1) and only 93% with the following identified species *Alloiococcus otitis*.

#### Case 2

A 85-year-man underwent cataract extraction of his right eye in December 2011 by phacoemulsification with posterior chamber IOI implantation through a superior clear corneal incision. 1 mg cefuroxime intracameral injection was performed at the end of the surgery. Postoperative treatment included topical tobramycine 3 mg/mL and dexamethasone 1 mg/mL TID for 4 weeks. The onemonth follow-up found a central corneal abscess that led to hospitalization. Corneal scrapings were obtained after topical anaesthesia as part as a "keratitis kit" and an intensive treatment by ticarcillin 6 mg/mL, gentamicin 30 mg/mL and vancomycin 50 mg/mL eye drops hourly was introduced. The corneal ulcer increased in depth and an amniotic membrane graft was performed. The patient was then treated with topical ticarcillin 6 mg/mL combined with topical vancomycin 50 mg/mL QID for 2 days. The outcome was favourable and the patient left the service with ciprofloxacine 3 mg/mL eye drops QID. One-month follow-up showed no recurrence of infection and a 20/125 best corrected visual acuity on right eye. The corneal scraping yielded a gram-positive bacillus after 4-day incubation at 37°C on 5% sheep-blood agar under anaerobic atmosphere. Sequencing the 16S rDNA PCR product obtained from the isolate yielded 988/

990 bases (99.8%) sequence similarity with the homologous sequence of *D. pigrum* reference strain (GenBank X70907). The minimum inhibitory concentration (MIC) determined by the disk diffusion method was < 0.25 mg/L for penicillin G, < 0.06 mg/L for amoxicillin, < 0.5 mg/L for doxycycline, < 0.25 for rifampicin and < 128 mg/L for gentamicin 500; the isolate was resistant to eryhromycin (MIC > 1 mg/L). In the meantime, additional microbiological analyses including fungal culture and the molecular detection of amoeba, bacteria, mycobacteria and herpes simplex virus (based on the 18S rDNA, 16S rDNA, *rpo*B and DNA polymerase genes, respectively) were negative.

### Case 3

A 71-year-female with history of rheumatoid arthritis came for a painful right eye with decreased visual acuity for one week. Rheumatoid-associated ocular dryness was treated by preservative-free hyaluronic acid eye drops. Despite topical non-steroidal anti-inflammatory drop (Indometacine, Chauvin, Montpellier, France), no improvement was seen and the patient came in our ophthalmology department one week later in February 2012. Initial visual acuity was limited to "hand movement". The initial slit-lamp examination found a central corneal whitish infiltrate associated wit severe corneal thinning and hypopyon. The corneal scraping was performed as part as a "keratitis kit" on her arrival in the service. Examination remains stable after ticarcillin 6 mg/mL, gentamicin 14 mg/mL and vancomycin 50 mg/mL eye drops hourly for one day. A central keratolysis associated with rheumatoid arthritis was suspected and a local treatment by topical dexamethasone 1 mg/mL was introduced. Initially, evolution was favourable with disappearance of hypopyon, but four days later, perforation occurred, treated with fibrin-glue. After corneal epithelial healing, the patient was treated with topical dexamethasone 1 mg/mL and neomycin 5 mg/mL TID. Biomicroscopy at one month showed a healing ulcer and a visual acuity limited to light perception was observed.

The corneal scraping yielded a gram-positive bacillus after 3-day incubation at 37°C on 5% sheep-blood agar under anaerobic atmosphere. Sequencing the 16S rDNA PCR product obtained from the isolate yielded 986/990 bases (99.7%) sequence similarity with the homologous sequence of D. pigrum reference strain (GenBank X70907). The MIC determined by the disk-diffusion method was of < 0.125 mg/L for penicillin G, < 0.25 mg/L for amoxicillin, < 0.25 mg/L for doxycycline, < 0.5 for rifampicin and < 64 mg/L for gentamicin 500; the isolate was resistant to eryhromycin (MIC > 1 mg/L). In the meantime, additional microbiological analyses including fungal culture and the molecular detection of amoeba, bacteria, mycobacteria and herpes simplex virus (based on the 18S rDNA, 16S rDNA, rpoB and DNA polymerase genes, respectively) were negative.

# Conclusions

In these cases, *D. pigrum* was firmly identified by PCRsequencing of the bacterial 16S rDNA since negative controls remained negative and no other *D. pigrum* strain was isolated or PCR-amplified in the laboratory during the previous weeks while it is now well established that the universal 16S rRNA gene-based detection of bacteria may lack sensitivity compared to culture for antibiotic-free specimens, as illustrated in two cases [9]. The failure to isolate the organism from the same specimen where *D. pigrum* DNA was PCR-amplified in one patient may be due to the inhibitory effect on growth of local antibiotic treatment prior to corneal sampling. Indeed, *D. pigrum* has been shown to be *in-vitro* susceptible to antibiotics used in these patients, including beta-lactams, fluoroquinolones and vancomycin [8].

Despite the fact that no organism was observed at direct microscopic observation of the clinical specimens, the *D. pigrum* organism herein detected was most likely a causal agent of keratitis in these patients because of no other known keratitis agent has been detected despite extensive culture-based and PCR-based laboratory investigations. They were three elderly patients who did not wear corneal contact lens. Potential risk factors included a recent cataract extraction in one patient (case n° 2) and rheumatoïd arthritis-sicca syndrome in another patient (case n° 3). These observations suggest that *D. pigrum* keratitis may

follow minor corneal trauma. Apart from a long, potentially unfavourable course, we found no sign or symptom that was particularly associated with *D. pigrum* keratitis.

A previous report recovered *D. pigrum* from six eye infections, including one case of blepharitis. All were erythromycin-resistant. The authors conclude that *D. pigrum* has the capability to cause eye infections [8]. Furthermore, one of two isolates which supported the initial description of *D. pigrum*, was isolated in 1991 from a bandage corneal contact lens and an eye swab from a patient with neurotrophic cornea complaining from discomfort and blurred vision [2]. However, no well-described case report of *D. pigrum* keratitis has been previously published and we herein report on the first case series. The three patients here reported have been observed among 500 keratitis patients over 5 years.

These cases illustrate that *D. pigrum* may be an emerging pathogen. Our experience also suggests that this unusual species may target elderly patients and produce a progressive and destructive course. A standardised "keratitis kit" (Figure 2) allows for systematic molecular testing of corneal specimen and the detection of anaerobes such as *D. pigrum* as reported in these three patients.

# Consent

Written informed consent was obtained from the patients for publication of these case reports and any accompanying



### images. A copy of the written consent is available for review by the Editor-in-Chief of this journal.

#### **Competing interests**

The authors declare that they have no competing interests.

#### Authors' contributions

MS, ET, DC and LH provided the clinical care of the reported patients and all were involved to draft the manuscript. OG and MD were involved in establishing the microbiological diagnosis. MD and LH conceived of the study, and participated in its design and coordination and helped to draft the manuscript. All authors read and approved the final version of the manuscript.

#### Funding

The funding for this cases' report was provided by internal resources from our departments.

#### Author details

<sup>1</sup>Ophthalmology department, Assistance Publique – Hôpitaux de Marseille, Marseille, France. <sup>2</sup>Bacteriology department, Pôle des Maladies Infectieuses, Assistance Publique – Hôpitaux de Marseille and Unité de Recherche sur les Maladies Infectieuses et Tropicales Emergentes (URMITE), UMR CNRS 7278, IRD 198, INSERM 1095, Faculté de médecine, Marseille, France. <sup>3</sup>Ophthalmology department, Hôpital Saint-Joseph, Marseille, France.

#### Received: 7 January 2013 Accepted: 2 July 2013 Published: 10 July 2013

#### References

- Miller PH, Facklam RR, Miller JM: Atmospheric growth requirements for *Alloiococcus* species and related gram-positive cocci. J Clin Microbiol 1996, 34:1027–1028.
- Aguirre M, Morrison D, Cookson BD, Gay FW, Collins MD: Phenotypic and phylogenetic characterization of some Gemella-like organisms from human infections: description of *Dolosigranulum pigrum* gen. nov., sp. nov. J Appl Bacteriol 1993, 75:608–612.
- Hoedemaekers A, Schulin T, Tonk B, Melchers WJ, Sturm PD: Ventilatorassociated pneumonia caused by *Dolosigranulum pigrum*. J Clin Microbiol 2006, 44:3461–3462.
- Lécuyer H, Audibert J, Bobigny A, Eckert C, Jannière-Nartey C, Buu-Hoï A, Mainardi JL, Podglajen I: *Dolosigranulum pigrum causing nosocomial* pneumonia and septicemia. *J Clin Microbiol* 2007, 45:3474–3475.
- Bittar F, Richet H, Dubus JC, Reynaud-Gaubert M, Stremler N, Sarles J, Raoult D, Rolain JM: Molecular detection of multiple emerging pathogens in sputa from cystic fibrosis patients. *PLoS One* 2008, 3:e2908.
- Lin JC, Hou SJ, Huang LU, Sun JR, Chang WK, Lu JJ: Acute cholecystitis accompanied by acute pancreatitis potentially caused by Dolosigranulum pigrum. J Clin Microbiol 2006, 44:2298–2299.
- Hall GS, Gordon S, Schroeder S, Smith K, Anthony K, Procop GW: Case of synovitis potentially caused by *Dolosigranulum pigrum*. J Clin Microbiol 2001, 39:1202–1203.
- Laclaire L, Facklam R: Antimicrobial susceptibility and clinical sources of Dolosigranulum pigrum cultures. Antimicrob Agents Chemother 2000, 44:2001–2003.
- Negoro E, Iwasaki H, Tai K, Ikegaya S, Takagi K, Kishi S, Yamauchi T, Yoshida A, Urasaki Y, Shimadzu M, Ueda T: Utility of PCR amplification and DNA microarray hybridization of 16S rDNA for rapid diagnosis of bacteremia associated with hematological diseases. Int J Infect Dis 2013, 17:271–276.

#### doi:10.1186/1471-2415-13-31

Cite this article as: Sampo et al.: Dolosigranulum pigrum keratitis: a three-case series. BMC Ophthalmology 2013 13:31.

# Submit your next manuscript to BioMed Central and take full advantage of:

- Convenient online submission
- Thorough peer review
- No space constraints or color figure charges
- Immediate publication on acceptance
- Inclusion in PubMed, CAS, Scopus and Google Scholar
- Research which is freely available for redistribution

) BioMed Central

Submit your manuscript at www.biomedcentral.com/submit