## **CASE REPORT**

## **BMC Ophthalmology**



# Histopathologic study of extraocular muscles in thyroid-associated ophthalmopathy coexisting with ocular myasthenia gravis: a case report



Ruiqi Ma<sup>1,2,3†</sup>, Yun Cheng<sup>1†</sup>, Lu Gan<sup>1,2,3</sup>, Xiaoting Zhou<sup>1,2,3</sup> and Jiang Qian<sup>1\*</sup>

### Abstract

**Background:** Coexistence of thyroid-associated ophthalmopathy (TAO) and ocular myasthenia gravis (OMG) is very rare. Little is known about the orbital histopathology associated with this condition. The authors reported a case of TAO coexisting with OMG and explored the histopathologic changes in extraocular muscles.

**Case presentation:** A 32-year-old man complaint of bilateral proptosis for 2 years. The patient was documented with a history of OMG and was treated with blepharoplasty to correct ptosis 3 years prior to presentation. Physical examination revealed right upper eyelid retraction resulting from the eyelid surgery. Computed tomographic scan demonstrated bilateral enlargement of the extraocular muscles. Thyroid function test confirmed hyperthyroid status. The patient was diagnosed with TAO (clinical activity score = 2/7) coexisting with OMG. Orbital decompression surgery reduced proptosis but resulted in new onset of left upper eyelid retraction because of the increased motor impulses to sustain evelid elevation. Extraocular muscles were sampled during surgery and subjected to histopathologic stain. The stain results were analyzed against samples from age-, gender- matched TAO and control (non-TAO non-OMG) subjects. The measurement of myofiber size and glycosaminoglycan/collagen-occupied area was repeated in 3 randomly chosen fields of each slide. The variation of myofiber size was larger in the TAO + OMG  $(289.9 \pm 142.5 \,\mu\text{m}^2)$  samples than the TAO (544.1  $\pm$  160.6  $\mu\text{m}^2$ ) and control (157.0  $\pm$  47.7  $\mu\text{m}^2$ ) samples. Glycosaminoglycan was more abundant in the TAO + OMG ( $48.8 \pm 12.2\%$ ) samples than the TAO ( $28.4 \pm 3.6\%$ ) and control ( $3.3 \pm 0.8\%$ ) samples. Collagen fibers accumulated in the TAO ( $60.5 \pm 6.4\%$ ) samples but not in the TAO + OMG ( $36.1 \pm 4.3\%$ ) and control ( $33.9 \pm 2.7\%$ ) samples. Typical OMG changes were observed in the TAO + OMG samples but not in the TAO and control samples. These changes included central nuclei, aggregation of mitochondria and fiber type grouping. The histopathologic findings of TAO + OMG were summarized as inhomogeneously enlarged muscle fibers and predominantly endomysial accumulation of glycosaminoglycan.

**Conclusion:** This study highlights the possibility of TAO coexisting with OMG and demonstrates the histopathologic features in this rare condition.

Keywords: Thyroid-associated ophthalmopathy, Ocular myasthenia gravis, Histopathology, Extraocular muscles

<sup>†</sup>Ruiqi Ma and Yun Cheng contributed equally to this work. <sup>1</sup>Department of Ophthalmology, Fudan Eye & ENT Hospital, Shanghai, China

Full list of author information is available at the end of the article



<sup>©</sup> The Author(s). 2020 **Open Access** This article is licensed under a Creative Commons Attribution 4.0 International License, which permits use, sharing, adaptation, distribution and reproduction in any medium or format, as long as you give appropriate credit to the original author(s) and the source, provide a link to the Creative Commons licence, and indicate if changes were made. The images or other third party material in this article are included in the article's Creative Commons licence, unless indicated otherwise in a credit line to the material. If material is not included in the article's Creative Commons licence and your intended use is not permitted by statutory regulation or exceeds the permitted use, you will need to obtain permission directly from the copyright holder. To view a copy of this licence, visit http://creativecommons.org/licenses/by/4.0/. The Creative Commons Public Domain Dedication waiver (http://creativecommons.org/publicdomain/zero/1.0/) applies to the data made available in this article, unless otherwise stated in a credit line to the data.

<sup>\*</sup> Correspondence: qianjiang@fudan.edu.cn

#### Background

Thyroid-associated ophthalmopathy (TAO), an autoimmune disorder of orbital tissues, commonly coexists with autoimmune thyroid diseases such as Graves' disease [1]. Besides thyroid dysfunction, 18.9% of the TAO patients were reported in a large case series with a second autoimmune disease, among which vitiligo (17.4%), chronic autoimmune gastritis (14.4%) and rheumatoid arthritis (12.8%) were most frequently identified [2]. Myasthenia gravis (MG) was also reported in this case series, but its prevalence was relatively low and was calculated as 0.1% in the TAO cases. MG is an autoimmune condition characterized by the symptom of muscle weakness which results from autoantibodies to neuromuscular junctions. Patients with symptoms confined to ocular muscles are classified as ocular MG (OMG) [3]. Approximately 15.0% of MG patients have a concurrent autoimmune disease, but co-occurrence of TAO and OMG is very rare [4]. As far as we know, only a few cases were reported in previous literature, and little is known about the histopathologic features underlying this rare condition [5]. Herein, the authors describe a case of TAO coexisting with OMG and compare the histopathologic findings in this patient with 3 TAO and 3 control (non-TAO non-OMG) subjects (matched by age and gender). This study was conducted in compliance with the Declaration of Helsinki, and patient consent was obtained for publishing identifiable photographs.

#### **Case presentation**

A 32-year-old man presented to a tertiary eye center with a 2-year progression of bilateral proptosis. Physical examination revealed prominent proptosis, mild conjunctival redness, inflamed plica and lower eyelid retraction in both eyes. The unnatural crease of the right upper eyelid resulted from an eyelid surgery 3 years prior to presentation (Fig. 1a, left). Before the eyelid surgery, he was documented with a 1-year history of right eye ptosis which worsened upon sustained upward gaze. The patient was suspected with OMG and underwent relative examinations. Both the neostigmine test and the ice-pack test reversed ptosis. The neurophysiological tests revealed no involvement of non-ocular muscles. Computed tomographic (CT) scan demonstrated thymus enlargement. Although serologic tests detected no antibodies against acetylcholine receptors, the other clinical findings secured the diagnosis of OMG. The patient underwent total thymectomy, and the histopathologic diagnosis was thymic hyperplasia. After surgery, the ocular symptoms showed no improvement. The patient was then treated with right eye blepharoplasty to "correct ptosis" in an oculoplastic medical facility. The surgery partially relieved the right eve ptosis but resulted in mild drooping of the left eyelid. One year later, the symptom of bilateral proptosis developed.

At presentation, the patient reported no symptoms of diplopia, numbness, orbicularis weakness, or generalized weakness. Extraocular motility showed slight restriction at upgaze in both eyes. Hertel exophthalmometer readings were 23 mm in the right eye and 25 mm in the left eye. CT scan revealed bilateral enlargement of the inferior rectus and inferior oblique, and mild thickening of the medial rectus and superior rectus muscles in both eyes (Fig. 1a, right). His thyroid function was consistent with the laboratory findings of Graves' disease, showing decreased thyroid-stimulating hormone (TSH) and positive TSH receptor antibody (see Table 1 in Additional file 1 which

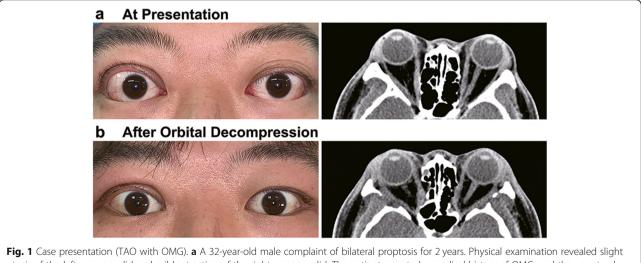

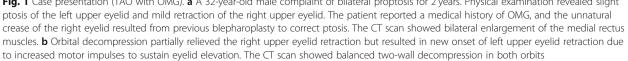

| Table 1 Histopathologic findings of extraocular muscles in |  |
|--|--|
| OMG reported in literature                                 |  |

| Light Microscopy   | Electron Microsopy  |
|--|---|
| Myofiber atrophy, central nucleus  | Myofibrillar loss and disarray,<br>Z-line streaming   |
| Fatty replacement of myofibers,<br>lipid vacuoles  | Subsarcolemmal aggregates of swollen mitochondria   |
| Lymphocytic infiltration   | Intramyocellular/Intranuclear<br>lipid vacuoles   |
| Sporadic aggregation of mitochondria   | Collagen deposition between myofibers   |
| Others: focal thickening of basal<br>lamina, intermyofibrillar deposition<br>of glycogen | Others: pyknotic nucleus,<br>sarcoplasmic reticulum<br>dilatation, autophagic<br>vacuoles containing<br>lipofuscins |

OMG, ocular myasthenia gravis

References: Europa TA et al. 2019 [6], Rautenbach RM et al. 2017 [7]

demonstrates the laboratory test results of this patient). After consultation with endocrinologist, the patient was prescribed with methimazole to rehabilitate thyroid function. In terms of smoking status, the patient was a current smoker with an average of 6 cigarettes per day for 4 years. Based on the medical history and the clinical findings, a diagnosis of TAO coexisting with OMG was established. The clinical activity score (CAS) of TAO was rated as 2 out of 7 based on the congestive conjunctiva and the inflamed caruncle/plica. The CAS suggested inactive stage of TAO, and neither glucocorticoid nor radiotherapy was considered effective in inactive TAO. Once retrieved euthyroid status, the patient underwent balanced twowall decompression in both orbits to reduce proptosis (Fig. 1b, right). The right eyelid retraction improved after surgery, but the left eye developed new onset of upper eyelid retraction (Fig. 1b, left). This symptom probably resulted from increased motor impulses to sustain eyelid elevation [8].

Small samples of the lateral rectus (2–3 mm length, 1– 2 mm diameter) were obtained from both eyes during the decompression surgery. The pathology department provided paraffin blocks of the extraocular muscles obtained from 3 age-, gender- matched TAO subjects and 3 non-TAO non-OMG subjects (see Table 2 and 3 in Additional file 1 which demonstrate the clinical features of the recruited subjects). These samples were subjected to histopathologic stain, and bright-field images were taken with Leica microscope. Data were repeatedly measured in 3 randomly chosen fields of each slide and analyzed with Image J software. Hematoxylin-eosin stain demonstrated diffuse lymphocytic infiltration and myofiber hypertrophy in the TAO + OMG and TAO samples (Fig. 2a). The variation of myofiber size was relatively larger in the TAO + OMG samples compared with the TAO and control samples (Fig. 2a). Alcian blue stain revealed accumulation of glycosaminoglycan (Fig. 2b blue) in the TAO + OMG and TAO samples, and the glycosaminoglycan-occupied area was much larger in the TAO + OMG samples than in the TAO samples (Fig. 2b). Masson stain demonstrated accumulation of collagen fibers (Fig. 2c blue) in the TAO samples but not in the TAO + OMG samples (Fig. 2c). The  $\alpha$ SMA immunostain results were consistent with the Masson results, showing stronger reactivity in the TAO samples than in the TAO + OMG samples (Fig. 3a brown). The glycogen in myofibers was revealed by periodic acid Schiff stain (Fig. 3b red), showing that glycogen aggregated at the endomysial sites in the TAO samples and segmentally distributed in the control samples. Both features were observed in the TAO + OMG samples, suggesting the pathogenesis of TAO + OMG may differ from TAO. Typical histopathologic findings of OMG were also observed in the TAO + OMG samples, including fiber type grouping (one fiber surrounded by fibers of the same histologic type) on ATPase stain (Fig. 3c, weak for type I fibers and strong for type II fibers), central nuclei on hematoxylin-eosin stain (Fig. 3d, white arrowheads), and focal aggregation of mitochondria on Gomori's trichrome stain (Fig. 3e, black arrowheads). The histopathologic features in the TAO + OMG samples were summarized as inhomogeneously enlarged myofibers, remarkable deposition of glycosaminoglycan, and a lack of collagen fiber accumulation.

#### **Discussion and conclusions**

Co-occurrence of TAO and MG is very rare. Based on a retrospective study of 1482 MG cases, only 20 cases (1.3%) were identified with TAO [9]. Several risk factors may contribute to the development of coexisting autoimmune disorders, including early-onset of MG, thymic hyperplasia and previous thymectomy. Early-onset MG is defined as an onset of MG before the age of 50 yearold. This subgroup is associated with HLA-DR3, HLA-B8, and non-HLA genes that are known to influence the immune system [4]. The early-onset MG also has propensity to coexist with thymic hyperplasia which aggravates the development of concurrent autoimmune diseases [9]. Thymectomy is another risk factor for new onset of autoimmune disorders. In a multicenter study of 85 patients who underwent thymectomy, 7 patients (8.2%) developed autoimmune disorders after surgery [10]. As a results, the treatment method for thymic hyperplasia remains controversial. In our study, the patient was an early-onset MG with a medical history of thymectomy due to thymic hyperplasia. The risk factors mentioned above were identified in this case and thus may collectively contribute to the pathogenesis of concurrent TAO and OMG.

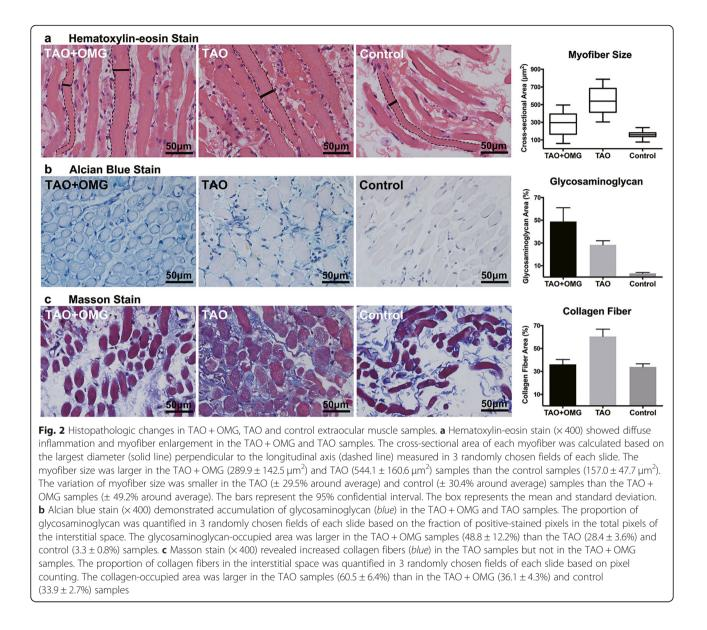

Previous studies have unveiled several histopathologic features of extraocular muscles in TAO and in OMG patients. In TAO, the extraocular muscles are characterized by lymphocytic infiltration, myofiber hypertrophy, hyaluronan accumulation, and deposition of collagen fibrils [11]. Our findings in the TAO samples are consistent with these typical changes. In OMG, the extraocular muscles were reported with muscle fiber atrophy and mitochondrial abnormalities (Table 1). These distinctive features are attributed to impaired neuromuscular transmission and neurogenic muscle weakness [6]. Owing to the rarity of concurrent TAO and OMG, little is known about the histopathologic findings of extraocular muscles in this rare condition. Based on our study, both the TAO and OMG features were observed in the TAO + OMG samples. The TAOrelated changes included hyaluronan deposition and endomysial aggregation of glycogen, and the coexisting OMG-related changes included central nuclei, focal distribution of mitochondria and fiber type grouping. The typical change in the TAO + OMG samples is larger deviation of myofiber size than the TAO and control samples. This phenomenon probably results from a mutual interaction between TAO-related hypertrophy and MG-related atrophy [7]. Moreover, we noticed several other distinctive features in the TAO + OMG samples, including lack of fibrosis (typical in TAO), absence of fatty replacement (typical in OMG) and focal aggregation of

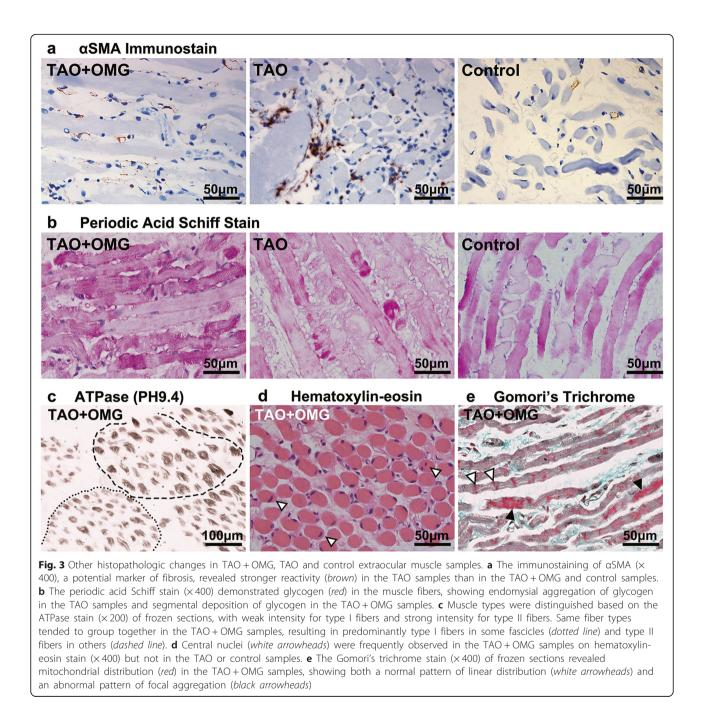

hyaluronan at the endomysial sites. These findings collectively suggest that coexistence of TAO and OMG may follow a distinct pathogenic process rather than an overlapping process of TAO and OMG. Notably, a growing evidence supports the concept that the male TAO patients are more prone to develop active and severe clinical symptoms than the female patients [12]. Previous studies also unveiled a gender bias in co-occurrence of thyroid disease and MG, suggesting that the prevalence in female population was higher than the male population [9, 10]. Since all subjects we recruited were male, it is necessary to address that the data in our study can not represent the real distribution in general population.

To conclude, the authors reported the clinical and histopathologic features of a rare case with cooccurrence of TAO and OMG. The study highlights the possibility of coexisting conditions in TAO and OMG patients and provides evidence of unique pathogenic changes in this rare condition. Further study is necessary to investigate the pathogenesis of coexisting autoimmune disorders.

#### Supplementary information

Supplementary information accompanies this paper at https://doi.org/10. 1186/s12886-020-01431-y.

**Additional file 1.** Demonstrates the clinical information of the TAO + OMG, TAO and control subjects.

#### Abbreviations

TAO: Thyroid-associated ophthalmopathy; MG: Myasthenia gravis;; OMG: Ocular myasthenia gravis; CT: Computed tomographic; TSH: Thyroidstimulating hormone; CAS: Clinical activity score

#### Acknowledgements

Not applicable.

#### Authors' contributions

RM and YC conceived and designed the study; JQ served as the scientific advisor; RM, YC, LG and XZ collected and analyzed data; RM drafted the manuscript; YC and JQ edited and revised the manuscript; All authors read and approved the final version of the manuscript.

#### Funding

This work was supported by the National Natural Science Foundation of China [grant number 81970835, 81800867]. The funding organization played no role in the study design, patient recruitment or data interpretation.

#### Availability of data and materials

The datasets used and/or analyzed during the current study are available from the corresponding author on reasonable request.

#### Ethics approval and consent to participate

Not applicable.

#### Consent for publication

The risks of identification of all recruited patients were minimized. Written consent for publication was obtained from each patient. The consent included a statement that authorized the authors to publish patient's photos and data for research purposes in an anonymous manner. Copy of the written consents are available for review by the Editor of this journal.

#### **Competing interests**

The authors declare that they have no competing interests.

#### Author details

<sup>1</sup>Department of Ophthalmology, Fudan Eye & ENT Hospital, Shanghai, China. <sup>2</sup>NHC Key Laboratory of Myopia, Fudan University, Shanghai, China. <sup>3</sup>Laboratory of Myopia, Chinese Academy of Medical Sciences, Shanghai, China.

#### Received: 19 November 2019 Accepted: 13 April 2020 Published online: 22 April 2020

#### References

- 1. Smith TJ, Hegedüs L. Graves' disease. N Engl J Med. 2016;375:1552-65.
- Ferrari SM, Fallahi P, Ruffilli I, Elia G, Ragusa F, Benvenga S, et al. The association of other autoimmune diseases in patients with Graves' disease (with or without ophthalmopathy): review of the literature and report of a large series. Autoimmun Rev. 2019;18:287–92.
- Cortés-Vicente E, Álvarez-Velasco R, Segovia S, Paradas C, Casasnovas C, Guerrero-Sola A, et al. Clinical and therapeutic features of myasthenia gravis in adults based on age at onset. Neurology. 2020. https://doi.org/10.1212/ WNL.00000000008903.
- 4. Gilhus NE. Myasthenia gravis. N Engl J Med. 2016;375:2570-81.
- An R, Li Y, Yang BY, Wang H, Xu YM. Rare co-occurrence of ocular myasthenia gravis and thyroid-associated Orbitopathy (Ophthalmopathy) in an individual with hypothyroidism. Front Endocrinol. 2019;9:801.
- Europa TA, Nel M, Heckmann JM. A review of the histopathological findings in myasthenia gravis: clues to the pathogenesis of treatment-resistance in extraocular muscles. Neuromuscul Disord. 2019;29:381–7.

- Rautenbach RM, Pillay K, Murray ADN, Heckmann JM. Extraocular muscle findings in myasthenia gravis associated treatment-resistant Ophthalmoplegia. J Neuroophthalmol. 2017;37:414–7.
- Kumar S, Sharma VK. Unmasking ptosis in both eyes. N Engl J Med. 2017; 377:e1.
- Chen YL, Yeh JH, Chiu HC. Clinical features of myasthenia gravis patients with autoimmune thyroid disease in Taiwan. Acta Neurol Scand. 2013;127: 170–4.
- Bernard C, Frih H, Pasquet F, Kerever S, Jamilloux Y, Tronc F, et al. Thymoma associated with autoimmune diseases: 85 cases and literature review. Autoimmun Rev. 2016;15:82–92.
- Taylor PN, Zhang L, Lee RWJ, Muller I, Ezra DG, Dayan CM, et al. New insights into the pathogenesis and nonsurgical management of graves orbitopathy. Nat Rev Endocrinol. 2020;16:104–16.
- Li Q, Ye H, Ding Y, Chen G, Liu Z, Xu J, et al. Clinical characteristics of moderate-to-severe thyroid associated ophthalmopathy in 354 Chinese cases. PLoS One. 2017;12:e0176064.

#### **Publisher's Note**

Springer Nature remains neutral with regard to jurisdictional claims in published maps and institutional affiliations.

#### Ready to submit your research? Choose BMC and benefit from:

- fast, convenient online submission
- · thorough peer review by experienced researchers in your field
- rapid publication on acceptance
- support for research data, including large and complex data types
- gold Open Access which fosters wider collaboration and increased citations
- maximum visibility for your research: over 100M website views per year

#### At BMC, research is always in progress.

Learn more biomedcentral.com/submissions

