CASE REPORT

BMC Ophthalmology

Open Access

A case report of optic neuropathy following dacryocystorhinostomy in a 57-year-old female patient with May-Hegglin anomaly



Seung Uk Lee¹, Hyoun Do Huh², Hyun Kyung Cho² and Su Jin Kim^{3,4*}

Abstract

Background: We report a rare case of optic neuropathy following dacryocystorhinostomy (DCR) in a 57-year-old female patient with May-Hegglin anomaly.

Case presentation: The patient was presented with sudden onset of vision loss for the left eye after DCR under general anesthesia. Her best corrected visual acuity was light perception in the left eye. Relative afferent pupillary defect was detected in her left eye. Magnetic resonance imaging of the orbit revealed an hyperintensity at the intra-orbital segment of the left optic nerve on T2-weighted image and Flair image. The patient was diagnosed with acute postoperative optic neuropathy and treated with methylprednisolone. Although her vision partially improved, she was left with a visual field defect in the left eye.

Conclusions: In patients with hematologic diseases, postoperative vision loss can occur following even minor surgery under general anesthesia, such as DCR. Therefore, preoperative counseling regarding the risk of visual loss should be given to high-risk patients.

Keywords: Dacryocystorhinostomy, May-Hegglin anomaly, Optic neuropathy

Background

We report a rare case of an optic neuropathy following dacryocystorhinostomy (DCR) in a 57-year-old female patient with May-Hegglin anomaly. Generally speaking, a DCR surgery is a very common and safe procedure that is conducted successfully throughout the world. In its positive context, a DCR can improve the subjective symptoms and the quality of life of patients with nasolacrimal duct obstructions [1]. However, it is noted that rare complications can occur, including hemorrhage, infection, cerebrospinal fluid leakage, and damage to the

Full list of author information is available at the end of the article

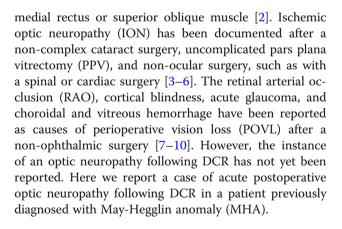

Case presentation

A 57-year-old female presented with vision loss in the left eye during the restoration of consciousness after endoscopic DCR surgery for the left eye. In this case, the



© The Author(s). 2020 **Open Access** This article is licensed under a Creative Commons Attribution 4.0 International License, which permits use, sharing, adaptation, distribution and reproduction in any medium or format, as long as you give appropriate credit to the original author(s) and the source, provide a link to the Creative Commons licence, and indicate if changes were made. The images or other third party material in this article are included in the article's Creative Commons licence, unless indicated otherwise in a credit line to the material. If material is not included in the article's Creative Commons licence and your intended use is not permitted by statutory regulation or exceeds the permitted use, you will need to obtain permission directly from the copyright holder. To view a copy of this licence, visit http://creativecommons.org/licenses/by/4.0/. The Creative Commons Public Domain Dedication waiver (http://creativecommons.org/publicdomain/zero/1.0/) applies to the data made available in this article, unless otherwise stated in a credit line to the data.

^{*} Correspondence: pearlsj@hanmail.net

³Department of Ophthalmology, Pusan National University Yangsan Hospital, Pusan National University School of Medicine, 20, Geumo-ro, Mulgeum-eup, Yangsan-si, Gyeongsangnam-do 50612, South Korea

⁴Research Institute for Convergence of Biomedical Science and Technology, Pusan National University Yangsan Hospital, 20, Geumo-ro, Mulgeum-eup, Yangsan-si 50612. South Korea

DCR surgery was performed under general anesthesia. Notably, 2 ml of 1% lidocaine with 1:100,000 epinephrine was injected into the axilla of the middle turbinate and the frontal process of the maxilla using a dental syringe. In this case, the neurosurgical patties soaked in 2 ml of 1:1000 epinephrine were inserted between the inferior turbinate and the nasal septum and in the middle meatus to achieve topical decongestion. In the process of making mucosal flap and incision, the patient had a higher bleeding tendency than was noted with other patients, and a suction diathermy was used meticulously for the incidence of hemostasis. For this reason, it did not lead to a major bleeding in this case.

patient's medical history was notable for The thrombocytopenia and MHA. Upon review, the patient denied temporal headache, pain, or flashes. When tested, the patient's best-corrected visual acuity (BCVA) was 20/ 20 in the right eye and light perception in the left eye. Her intraocular pressure (IOP) was 14 mmHg in the right eye and 16 mmHg in the left eye. Her visual field test result was normal for the right eye. However, the test could not be conducted for the left eye due to the incidence of poor vision. When tested with the swinging flashlight maneuver, a relative afferent pupillary defect was found in the left eye of the patient. Her extraocular movements were noted as being full and painless. However, mild periorbital bruising and swelling were detected in the left eye. Additionally, there was mild maxillary sinusitis noted as well. However, it was shown there was no underlying disease in the other sinuses. On the funduscopic examination, there were no obvious abnormal findings in the macula of either eye. The use of a fluorescent angiography did not reveal leakage or a filling defect at the disc. The baseline testing included blood tests to evaluate syphilis, systemic lupus erythematosus, and neuromyelitis optica. Her erythrocyte Page 2 of 5

sedimentation rate and C-reactive protein results were noted as normal. Her pre-operative platelet count was 61×10^3 /mm³. A chest x-ray was performed to evaluate sarcoidosis. She was transfused with six units of platelets preoperatively, which increased her platelet count to 123×10^3 /mm³. No other cause of optic neuropathy was found in this evaluation.

The pattern visual evoked potential revealed delayed P100 latency (Fig. 1). Her electroretinogram showed normal electrical activity in the retina. The magnetic resonance imaging (MRI) of the orbit revealed a focal hyperintensity within the intra-orbital segment of the left optic nerve on the T2-weighted image (T2-WI) and flair image. At evaluation, the MRI showed an enhancement on the T1 post-contrast imaging (Fig. 2). It did not show any demyelinating disease in the brain. The patient was diagnosed with left optic neuropathy and treated with 1 g/day of intravenous methylprednisolone for 3 days, followed by 1 mg/kg/day of oral prednisone with subsequent dose tapering. It is noted that the patient's BCVA improved to 20/30 after the treatment. Although her vision improved, she was left with a visual field defect in the left eye.

Discussion and conclusions

Perioperative vision loss (POVL) is a rare but devastating consequence of ocular or non-ocular surgery. To this end, the nonarteritic anterior ischemic optic neuropathy (NAION) after cataract surgery or PPV has been reported to result from increased intraocular pressure (IOP), raised intra-orbital pressure from a retrobulbar anesthetic, facedown position, systemic peri-operative hypotension, or a combination of these factors [3, 4, 11, 12]. For this reason, the causes of visual impairment in patients undergoing nonocular surgery under general anesthesia can be categorized

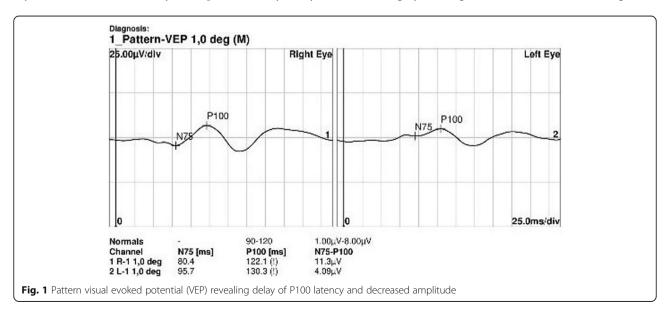

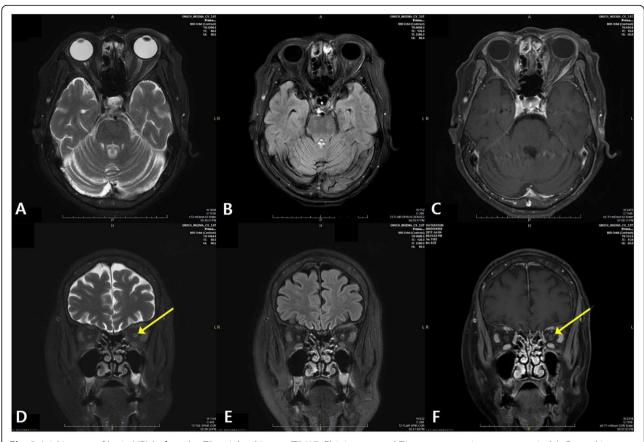

Fig. 2 Axial images of brain MRI (**a**, **b** and **c**: T2-weighted image (T2-WI), Flair images, and T1 post contrast images, respectively). Coronal images of brain MRI (**d**, **e** and **f**: T2-WI, Flair images, and T1 post contrast images, respectively). T2-WI (**d**) revealing hyperintensity in the intra-orbital segment of the left optic nerve (arrow). T1 post contrast images (**f**) revealing enhancement in the same level (arrow)

into three main types: ION, retinal vascular occlusion, and cortical vision loss due to a perioperative stroke. The particularly high incidence of ION after coronary artery bypass grafts might be due to an increased blood viscosity caused by induced hypothermia, leading to a watershed injury to the optic nerve head [13–15]. The IOP may also play a role in these cases, because IOP spikes have been demonstrated when bypass circulation begins and the IOP may remain elevated for days after surgery. ION following spinal fusion is most commonly associated with posterior ischemic optic neuropathy (PION) [5]. Ischemia in PION involves the portion of the optic nerve perfused by the small vessels of a pial capillary plexus between the orbital apex posteriorly and the point at which the central retinal artery enters the nerve at its mid-point. As noted, prone positioning can decrease venous outflow by increasing intra-abdominal and intrathoracic pressure, raise IOP, and decrease perfusion pressure of the optic nerve head [16].

In the present case, the patient was diagnosed with MHA, a rare hematological disorder. MHA is characterized by various degrees of thrombocytopenia, giant platelets, and basophilic, cytoplasmic inclusion bodies in the granulocytes [17, 18]. Here, thrombocytopenia occurs in approximately 50% of the patients with MHA. Likewise, the clinical manifestations vary and range from mild bleeding not requiring specific treatment to severe bleeding episodes following trauma or surgery that require the administration of blood products [17, 18]. To the author's knowledge, there are no guidelines for preoperative prophylaxis in MHA patients. In general, a platelet count of $\geq 50 \times 10^9$ /L is recommended for safe procedures [18]. The present patient experienced neither spontaneous hemorrhage nor other complications before. She was transfused with platelets before the DCR surgery to prevent complications which were associated with bleeding.

The possible differential diagnoses of this patient included traumatic optic neuropathy, compressive optic neuropathy, inflammatory optic neuropathy, anterior ischemic optic neuropathy (AION), and PION. During the surgery, there was more bleeding tendency than expected, but hemostasis was well done, in order that there was not much bleeding and there were no other problems noted. Since the pupillary reaction was observed during operation, we could rule out direct trauma to the optic nerve by needle. Additionally, as the IOP may be

elevated as the injected local anesthetic material passes to the retrobulbar area, or retrobulbar bleeding occurs by needle injury, or the eyeball was pressed inadvertently by the surgeon or assistant, this may play a factor or a role in the occurring AION. However, on funduscopic examination, there was no optic disc edema or peripapillary hemorrhage. The patient's visual acuity was improved with methylprednisolone. Thus, the possibility of an ION is low. The optic nerve may have been damaged by adrenaline-induced vasospasm, but this is less likely because the concentration and amount of adrenaline were used the same as usual surgery. Bleeding during surgery might have temporarily resulted in hypoperfusion and ischemia to the optic nerve head. Also, the existence of a PION due to hypotension seems to be the most likely cause of this event.

In this case, despite pre-operative platelet transfusion and uncomplicated surgery, the patient developed vision loss, presumably due to posterior ischemic optic neuropathy. Her underlying hematologic abnormality might have increased the risk of bleeding and caused optic neuropathy. In patients with hematologic diseases, postoperative vision loss can occur following even minor surgery under general anesthesia, such as a DCR. Therefore, preoperative counseling regarding the risk of POVL should be given to high-risk patients, and appropriate prevention should be conducted to minimize the advent of any unanticipated events that can cause devastating visual morbidity.

Abbreviations

DCR: Dacryocystorhinostomy; ION: Ischemic optic neuropathy; PPV: Pars plana vitrectomy; RAO: Retinal arterial occlusion; POVL: Perioperative vision loss; MHA: May-hegglin anomaly; BCVA: Best-corrected visual acuity; IOP: Intraocular pressure; MRI: Magnetic resonance imaging; NAION: Nonarteritic anterior ischemic optic neuropath; PION: Posterior ischemic optic neuropathy; AION: Anterior ischemic optic neuropathy

Acknowledgements

This study was not presented at any other paper.

Authors' contributions

KSJ and LSU is responsible for acquisition of the clinical information and writing up of the manuscript. HHD and CHK is responsible for acquisition of the clinical information and reviewing the manuscript. All authors read and approved the final manuscript.

Funding

No funding was received for this research.

Availability of data and materials

All data have been presented within the manuscript and in the form of images.

Ethics approval and consent to participate

Informed consent was obtained from all individual participants included in the study.

Consent for publication

Written informed consent was obtained from the patient for publication of this Case report and any accompanying images. A copy of the written consent is available for review by the Editor of this journal.

Competing interests

All authors certify that they have no affiliations with or involvement in any organization or entity with any financial interest, or other equity interest, or non-financial interest in the subject matter or materials discussed in this manuscript.

Author details

¹Department of Ophthalmology, School of Medicine, Kosin University, #34 Amnam-dong. Seo-gu, Busan 602-702, South Korea. ²Department of Ophthalmology, College of Medicine, Gyeongsang National University, Gyeongsang National University Changwon Hospital, 121, Samjeongja-ro, Changwon, Gyeongsangnam-do 51476, South Korea. ³Department of Ophthalmology, Pusan National University Yangsan Hospital, Pusan National University School of Medicine, 20, Geumo-ro, Mulgeum-eup, Yangsan-si, Gyeongsangnam-do 50612, South Korea. ⁴Research Institute for Convergence of Biomedical Science and Technology, Pusan National University Yangsan Hospital, 20, Geumo-ro, Mulgeum-eup, Yangsan-si 50612, South Korea.

Received: 14 January 2020 Accepted: 13 April 2020 Published online: 19 April 2020

References

- Sipkova Z, Vonica O, Olurin O, Obi EE, Pearson AR. Assessment of patientreported outcome and quality of life improvement following surgery for epiphora. Eye (Lond). 2017;31(12):1664–71.
- Bernal-Sprekelsen M, Alobid I, Miret JM. Complications of Endoscopic DCR. In: Weber RK, Keerl R, Schaefer SD, Della Rocca RC, editors. Atlas of Lacrimal Surgery, 1st ed. New York: Springer Science & Business Media; 2007. p. 87– 90.
- Moradi A, Kanagalingam S, Diener-West M, Miller NR. Post-cataract surgery optic neuropathy: prevalence, incidence, temporal relationship and fellow eye involvement. Am J Ophthalmol. 2017;175(3):183–93.
- Cunha LP, Cunha LV, Costa CF, Monteiro ML. Nonarteritic anterior ischemic optic neuropathy following pars plana vitrectomy for macular hole treatment: case report. Arg Bras Oftalmol. 2016;79(5):342–5.
- Lee LA, Roth S, Posner KL, Cheney FW, Caplan RA, Newman NJ, Domino KB. The American Society of Anesthesiologists Postoperative Visual Loss Registry: analysis of 93 spine surgery cases with postoperative visual loss. Anesthesiology. 2006;105(4):652–9.
- Rubin DS, Parakati I, Lee LA, Moss HE, Joslin CE, Roth S. Perioperative visual loss in spine fusion surgery: ischemic optic neuropathy in the United States from 1998 to 2012 in the nationwide inpatient sample. Anesthesiology. 2016;125(3):457–64.
- Biousse V, Nahab F, Newman NJ. Management of acute retinal ischemia: follow the guidelines! Ophthalmology. 2018;125(10):1597–607.
- Biousse V, Newman NJ. Ischemic optic neuropathies. N Engl J Med. 2015; 372(25):2428–36.
- De la Garza-Ramos R, Samdani AF, Sponseller PD, Ain MC, Miller NR, Shaffrey CI, Sciubba DM. Visual loss after corrective surgery for pediatric scoliosis: incidence and risk factors from a nationwide database. Spine J. 2016;16(4): 516–22.
- Gayat E, Gabison E, Devys JM. Case report: bilateral angle closure glaucoma after general anesthesia. Anesth Analg. 2011;112(1):126–8.
- Luscavage LE, Volpe NJ, Liss R. Posterior ischemic optic neuropathy after uncomplicated cataract extraction. Am J Ophthalmol. 2001;132(3):408–9.
- Bansal AS, Hsu J, Garg SJ, Sivalingam A, Vander JF, Moster M, Maguire JI, Regillo CD. Optic neuropathy after vitrectomy for retinal detachment: clinical features and analysis of risk factors. Ophthalmology. 2012;119(11): 2364–70.
- Holy SE, Tsai JH, McAllister RK, Smith KH. Perioperative ischemic optic neuropathy: a case control analysis of 126,666 surgical procedures at a single institution. Anesthesiol. 2009;110(2):246–53.
- 14. Berg KT, Harrison AR, Lee MS. Perioperative visual loss in ocular and nonocular surgery. Clin Ophthalmol. 2010;24(4):531–46.
- Nuttall GA, Garrity JA, Dearani JA, Abel MD, Schroeder DR, Mullany CJ. Risk factors for ischemic optic neuropathy after cardiopulmonary bypass: a matched case/control study. Anesth Analg. 2001;93(6):1401–16.
- Cheng MA, Todorov A, Tempelhoff R, McHugh T, Crowder CM, Lauryssen C. The effect of prone positioning on intraocular pressure in anesthetized patients. Anesthesiol. 2001;95(6):1351–5.

- Balduini CL, Pecci A, Savoia A. Recent advances in the understanding and management of MYH9-related inherited thrombocytopenias. Br J Haematol. 2011;154(2):161–74.
- Althaus K, Greinacher A. MYH9-related platelet disorders. Semin Thromb Hemost. 2009;35(2):189–203.

Publisher's Note

Springer Nature remains neutral with regard to jurisdictional claims in published maps and institutional affiliations.

- fast, convenient online submissionthorough peer review by experienced researchers in your field
- rapid publication on acceptance
- support for research data, including large and complex data types

Ready to submit your research? Choose BMC and benefit from:

- gold Open Access which fosters wider collaboration and increased citations
- maximum visibility for your research: over 100M website views per year

At BMC, research is always in progress.

Learn more biomedcentral.com/submissions

