CASE REPORT

Minoxidil induced central serous Chorioretinopathy treated with oral Eplerenone – a case report

Ramesh Venkatesh^{*}, Arpitha Pereira, Kushagra Jain and Naresh Kumar Yadav

Abstract

Background: Minoxidil solution has routinely been used for decades for the treatment of androgenic alopecia. Central serous chorioretinopathy (CSCR) is a rare side-effect noted following prolonged topical minoxidil therapy for androgenic alopecia. In this report, we describe a case of a 41-year-old young man who developed CSCR following prolonged therapy with topical Minoxidil solution and was treated with oral eplerenone.

Case presentation: A 41-year-old male presented to the retina clinic with complaints of seeing a black spot, blurred vision and metamorphopsia involving the right eye for the past 4 months. He was on treatment for androgenic alopecia with topical 5% Minoxidil application on scalp two times a day. He noticed the symptoms 8 months after starting the treatment and had stopped the medication since the past 2 months. On examination, best-corrected visual acuity was 20/20 in both eyes. Fundoscopic examination of the right eye with +78D lens on slit lamp revealed the presence of subretinal fluid and few focal spots of retinal pigment epithelial alterations. Optical coherence tomography scan evaluation showed the presence of subretinal fluid (SRF) and pachychoroid supporting the diagnosis of CSCR. Indocyanine green angiography revealed dilated hyperpermeable choroidal vasculature on the nasal side of the fovea in the early and later phases of the angiogram. The patient was diagnosed with CSCR as a possible consequence of the topical minoxidil solution. Patient was asked to avoid future use of Minoxidil and was started on oral eplerenone therapy 50 mg/day for 4 consecutive weeks. One month later, there was complete resolution of his symptoms and SRF. At the final follow-up visit, 2 months after starting the therapy, there was no recurrence of SRF.

Conclusion: CSCR is a rare side-effect noted following prolonged topical minoxidil therapy for androgenic alopecia. While we found oral eplerenone to be safe and effective, further studies would be required before it can be routinely used in the population.

Keywords: Central serous chorioretinopathy, Eplerenone, Minoxidil, Case report

Background

Since the last three decades, Minoxidil has been used as an effective treatment option in androgenic alopecia. However, its mechanism of action is not well understood. Studies in animals have shown that topical minoxidil affects the hair

* Correspondence: vramesh80@yahoo.com Department of Retina & Vitreous, Narayana Nethralaya, 121/C, Chord Road, 1st 'R' Block, Rajaji Nagar, Bengaluru 560010, India

BMC

ture entry of resting hair follicles into anagen phase [1, 2] Minoxidil probably has a similar action in humans as well. Minoxidil via its activated sulphated metabolite, Minoxidil sulphate causes K-ATP channels opening and vascular smooth muscle relaxation. In addition, minoxidil produces growth factors like vascular endothelial growth factor (VEGF) which promote hair growth [3-6] The common adverse reactions of topical minoxidil formulation are

growth by shortening the telogen phase and causing prema-

© The Author(s), 2020 Open Access This article is licensed under a Creative Commons Attribution 4.0 International License. which permits use, sharing, adaptation, distribution and reproduction in any medium or format, as long as you give appropriate credit to the original author(s) and the source, provide a link to the Creative Commons licence, and indicate if changes were made. The images or other third party material in this article are included in the article's Creative Commons licence, unless indicated otherwise in a credit line to the material. If material is not included in the article's Creative Commons licence and your intended use is not permitted by statutory regulation or exceeds the permitted use, you will need to obtain permission directly from the copyright holder. To view a copy of this licence, visit http://creativecommons.org/licenses/by/4.0/. The Creative Commons Public Domain Dedication waiver (http://creativecommons.org/publicdomain/zero/1.0/) applies to the data made available in this article, unless otherwise stated in a credit line to the data.





Open Access

limited to irritant and allergic contact dermatitis on the scalp [7] The local side effects following minoxidil therapy are dependent on the contact time of applied dose, concentration and percutaneous absorption of the drug [8] Ocular side-effects following topical minoxidil usage have rarely been reported [9, 10] In this report, we describe a rare ocular side effect of central serous chorioretinopathy (CSCR) developing after prolonged usage of 5% topical minoxidil solution which was treated with oral eplerenone.

Case presentation

A 41-year-old young healthy male entered the retina clinic with complaints of seeing a black spot, blurred vision and

metamorphopsia involving the right eye for the past 4 months. He was on treatment for androgenic alopecia with topical 5% Minoxidil application on scalp two times a day for a total time period of 10 months. He noticed the symptoms 8 months after starting the treatment. He was not seen by any other ophthalmologist previously and had stopped the medication on his own since the past 2 months. The patient denied using other medications or a history of previous treatment with corticosteroids. On examination, best-corrected visual acuity was 20/20 in both eyes. Intraocular pressure was 15 mmHg in both eyes. Anterior segment was unremarkable. Fundoscopic examination of the right eye with +78D lens on slit lamp

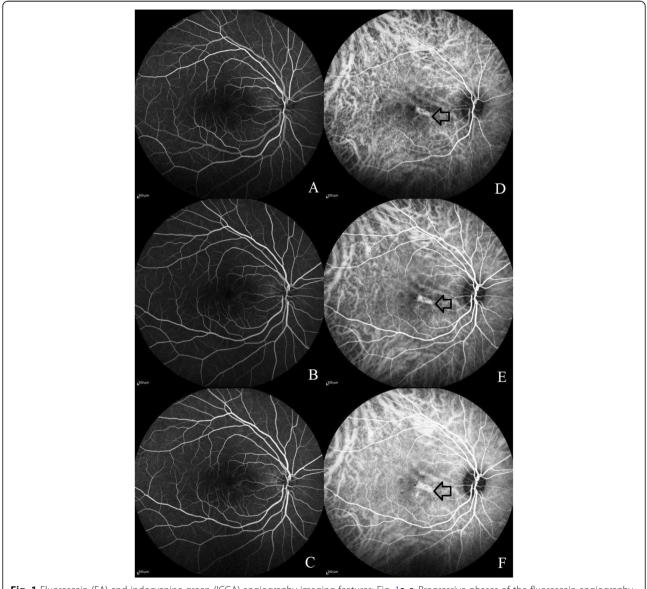

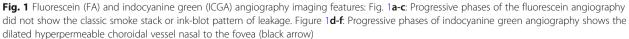

revealed central swelling located over the macula with presence of subretinal fluid (SRF) and few focal spots of retinal pigment epithelial alterations. Left eve fundus was normal. Optical coherence tomography (OCT) scan evaluation showed the presence of SRF with an irregular retinal pigment epithelium. On enhanced depth imaging OCT, dilated pachy choroidal vessels compressing the overlying Sattler's and choriocapillaris layer was noted nasal to the fovea. Subfoveal choroidal thickness measured was 425 µm. Fluorescein angiography did not show any classic smoke stack or ink-blot pattern of leaks. Indocyanine green angiography (ICGA) revealed dilated hyperpermeable choroidal vasculature on the nasal side of the fovea in the early and later phases of the angiogram corresponding to the pachy choroidal vessels seen on enhanced depth imaging OCT (Fig. 1). The patient was diagnosed with CSCR as a possible consequence of his topical minoxidil solution. Patient was asked to avoid future use of Minoxidil and was started on oral eplerenone therapy 50 mg/day for 4 consecutive weeks. Serum electrolytes and renal profile were done prior to starting the therapy. Blood investigations were normal. One month later, he was found to have complete resolution of his symptoms. OCT examination revealed complete resolution of SRF

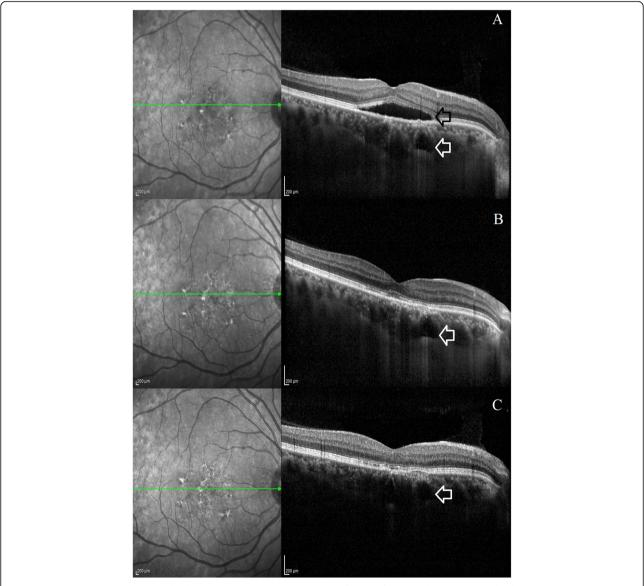

Fig. 2 Pre- and post-treatment optical coherence tomography (OCT) imaging findings following therapy with oral eplerenone. Figure 2**a**: This picture shows the subretinal fluid at the macula with irregular retinal pigment epithelial changes noted nasal to fovea (black arrow). There is increased choroidal thickness with presence of dilated pachy choroidal vessel nasal to fovea (white arrow). Figure 2**b**: OCT scan at 1-month shows complete subretinal fluid resolution following therapy with oral eplerenone. Figure 2**c**: OCT scan at 2-month shows no subretinal fluid after stopping oral eplerenone

and reduction in the subfoveal choroidal thickness (391 μ m). Oral eplerenone was discontinued and patient was asked to follow up the next month. No side-effects were reported following the intake of oral eplerenone. At the final follow-up visit, 2 months after starting the therapy, there was no recurrence of SRF and the subfoveal choroidal thickness further decreased to 344 μ m (Fig. 2). Written informed consent was obtained from the patient for utilising his clinical details for this manuscript. Permission for using the patient data for this report was obtained from institutional review board and ethics committee (C/ 2019/06/03).

Discussion and conclusion

Central serous chorioretinopathy is a hyperpermeable choroidal vascular disease characterised by serous detachment of the retina and/or retinal pigment epithelium (RPE) usually confined to the macula [11] In CSCR, the accumulation of SRF is mainly attributable to the imbalance between the increased choroidal vascular permeability and reduced SRF absorption by the RPE. The mechanisms for CSCR development following topical minoxidil therapy hypothesized are: 1) increased sympathetic activity leading to choroidal vasodilatation and choroidal vascular hyperpermeability 2) increased stimulation of VEGF causing increasing vascular permeability and 3) possible effects on the K-ATP channels on the RPE affecting its pumping mechanism and thereby leading to SRF accumulation [3, 5, 10] In our case, the choroidal vascular permeability changes were confirmed by ICGA and by increased choroidal thickness and pachy vessels seen on enhanced depth imaging OCT. Oral eplerenone in the treatment of CSCR has been suggested to work by decreasing the choroidal permeability and leakage through the blockage of the choroidal mineralocorticoid receptors [12, 13]. However, the drug's efficacy in patients with CSCR was refuted by a recent study by Lotery et al. [14] A similar case of CSCR following topical 2% minoxidil application was reported by Scarinci et al. [9] In their case, the complete resolution of SRF was achieved after 1-month of stopping Minoxidil therapy. In our case, the SRF persisted despite the patient stopping Minoxidil therapy for 2 months. Also, a higher concentration 5% Minoxidil solution was used by the patient in our case. As the SRF was persistent despite stopping Minoxidil, we decided to start the patient on oral eplerenone therapy. In our case, the SRF resolved 1 month after starting therapy with oral eplerenone and remained stable even at 2-month follow-up visit. Given the latest publication which shows that eplerenone is not superior to placebo for CSCR, the improvement in our patient was either random or was related to a late contribution of stopping minoxidil. Despite the use of minoxidil by the patient and the other case report published in the literature, the relationship between minoxidil and CSCR still remains unproven. It is possible that this is only by chance.

To conclude, CSCR is a rare side-effect noted following prolonged topical minoxidil therapy for androgenic alopecia.

Abbreviations

VEGF: Vascular endothelial growth factor; CSCR: Central serous chorioretinopathy; OCT: Optical coherence tomography; ICGA: Indocyanine green angiography; SRF: Subretinal fluid; RPE: Retinal pigment epithelium

Acknowledgements

None.

Authors' contributions

RV – treating the patient and writing the manuscript. KAJ – data/image acquisition and reviewing the manuscript. NKY and AP – reviewing the manuscript. All Authors read and approved the manuscript.

Funding

None to declare.

Availability of data and materials

The datasets used and/or analysed during the current study are available from the corresponding author on reasonable request.

Ethics approval and consent to participate

Written informed consent was obtained from the patient for utilising his clinical details for this manuscript. Permission for using the patient data for this report was obtained from Narayana Nethralaya institutional review board and ethics committee (C/2019/06/03).

Consent for publication

Written informed consent was obtained from the patient for publication of this case report and any accompanying images. A copy of the written consent is available for review by the Editor of this journal.

Competing interests

The authors declare that they have no competing interests.

Received: 24 October 2019 Accepted: 2 June 2020 Published online: 05 June 2020

References

- Mori O, Uno H. The effect of topical minoxidil on hair follicular cycles of rats. J Dermatol. 1990;17(5):276–81.
- Uno H, Cappas A, Brigham P. Action of topical minoxidil in the bald stumptailed macaque. J Am Acad Dermatol. 1987;16(3 Pt 2):657–68.
- Messenger AG, Rundegren J. Minoxidil: mechanisms of action on hair growth. Br J Dermatol. 2004;150(2):186–94.
- Yum S, Jeong S, Kim D, Lee S, Kim W, Yoo J-W, et al. Minoxidil Induction of VEGF Is Mediated by Inhibition of HIF-Prolyl Hydroxylase. Int J Mol Sci. 2017; 19(1).
- Lachgar S, Charvéron M, Bouhaddioui N, Neveux Y, Gall Y, Bonafé JL. Inhibitory effects of bFGF, VEGF and minoxidil on collagen synthesis by cultured hair dermal papilla cells. Arch Dermatol Res. 1996;288(8):469–73.
- Buhl AE, Waldon DJ, Baker CA, Johnson GA. Minoxidil sulfate is the active metabolite that stimulates hair follicles. J Invest Dermatol. 1990;95(5):553–7.
- Rossi A, Cantisani C, Melis L, Iorio A, Scali E, Calvieri S. Minoxidil use in dermatology, side effects and recent patents. Recent Patents Inflamm Allergy Drug Discov. 2012;6(2):130–6.
- Ferry JJ, Shepard JH, Szpunar GJ. Relationship between contact time of applied dose and percutaneous absorption of minoxidil from a topical solution. J Pharm Sci. 1990;79(6):483–6.
- Scarinci F, Mezzana P, Pasquini P, Colletti M, Cacciamani A. Central chorioretinopathy associated with topical use of minoxidil 2% for treatment of baldness. Cutan Ocul Toxicol. 2012;31(2):157–9.
- Rastmanesh R. Alopecia and ocular alterations: a role for Minoxidil? J Recept Signal Transduct Res. 2010;30(3):189–92.

- 11. Wang M, Munch IC, Hasler PW, Prünte C, Larsen M. Central serous chorioretinopathy. Acta Ophthalmol. 2008;86(2):126–45.
- Rahimy E, Pitcher JD, Hsu J, Adam MK, Shahlaee A, Samara WA, et al. A randomized double-blind placebo-control pilot study of EPLERENONE for the treatment of central serous CHORIORETINOPATHY (ECSELSIOR). Retina Phila Pa. 2018;38(5):962–9.
- Zucchiatti I, Sacconi R, Parravano MC, Costanzo E, Querques L, Montorio D, et al. Eplerenone versus observation in the treatment of acute central serous Chorioretinopathy: a retrospective controlled study. Ophthalmol Ther. 2018;7(1):109–18.
- Lotery A, Sivaprasad S, O'Connell A, Harris RA, Culliford L, Ellis L, et al. Eplerenone for chronic central serous chorioretinopathy in patients with active, previously untreated disease for more than 4 months (VICI): a randomised, double-blind, placebo-controlled trial. Lancet Lond Engl. 2020; 395(10220):294–303.

Publisher's Note

Springer Nature remains neutral with regard to jurisdictional claims in published maps and institutional affiliations.

Ready to submit your research? Choose BMC and benefit from:

- fast, convenient online submission
- · thorough peer review by experienced researchers in your field
- rapid publication on acceptance
- support for research data, including large and complex data types
- gold Open Access which fosters wider collaboration and increased citations
- maximum visibility for your research: over 100M website views per year

At BMC, research is always in progress.

Learn more biomedcentral.com/submissions

