RESEARCH

Open Access

Patients with unilateral retinal vein occlusion show reduced radial peripapillary capillary density in their fellow eyes



Lingling Fan¹, Yazhou Zhu¹, Xiaomei Sun¹, Jinguo Yu² and Hua Yan^{2*}

Abstract

Background: To evaluate the radial peripapillary capillary (RPC) density in the fellow eyes of unilateral retinal vein occlusion (RVO) patients using optical coherence tomography angiography (OCTA), and further analyze the correlation between RPC density and peripapillary retinal nerve fiber layer (RNFL) thickness.

Methods: Seventy-eight unilateral RVO patients and 70 normal controls were included in the study. OCTA was conducted with the 4.5 × 4.5-mm scan pattern centered on the optic nerve head, and the RPC density and peripapillary RNFL thickness were quantified.

Results: The peripapillary RNFL in the RVO fellow eyes was significantly thinner than in normal controls in the average, inferior-hemisphere, inferior quadrant, and temporal quadrant (P < 0.05, respectively). The RPC density in the fellow eyes was also significantly lower in the average, inferior-hemisphere, nasal quadrant, and temporal quadrant ((P < 0.05, respectively)). There were no significant differences in RNFL thickness and RPC density between branch RVO fellow eyes and central RVO fellow eyes. Pearson's correlation analysis showed significant positive correlations between the RPC density and RNFL thickness in all measurements (P < 0.001, respectively).

Conclusions: The regional RPC density was reduced in the RVO fellow eyes, which might contribute to peripapillary RNFL thinning in the corresponding region, suggesting the influence of systemic risk factors on RVO. OCTA may offer new insights into the pathophysiology of RVO.

Keywords: Retinal vein occlusion, Optical coherent tomography angiography, Radial peripapillary capillary, Optic nerve head, Retinal nerve fiber layer, Vessel density

Introduction

Retinal vein occlusion (RVO) is a relatively common retinal vascular disease and may cause significant loss of vision. RVO is subdivided into central RVO (CRVO) and branch RVO (BRVO) according to the blocked vessel. The pathogenesis of RVO is unclear and has been thought to be caused by vascular wall pathology, hemodynamic

*Correspondence: zyyyanhua@tmu.edu.cn

² Department of Ophthalmology, Tianjin Medical University General

Hospital, No. 154, Anshan Road, Tianjin 300052, China

Full list of author information is available at the end of the article

abnormalities, hemorheological changes, or compression of neighboring tissues, leading to thrombosis [1, 2].

Many studies have reported that the incidence of glaucoma in RVO patients is significantly higher than that in the general population, and, conversely, that the incidence of RVO in glaucoma patients is also higher than in the general population, suggesting a common pathogenic mechanism [3–6]. It has also been reported that the thickness of the retinal nerve fiber layer (RNFL) was reduced in the fellow eyes of unilateral RVO patients compared with that of normal control eyes [7]. Scripsema et al. reported a correlation between RNFL thinning and the decrease of peripapillary capillary density in



© The Author(s) 2021. **Open Access** This article is licensed under a Creative Commons Attribution 4.0 International License, which permits use, sharing, adaptation, distribution and reproduction in any medium or format, as long as you give appropriate credit to the original author(s) and the source, provide a link to the Creative Commons licence, and indicate if changes were made. The images or other third party material in this article are included in the article's Creative Commons licence, unless indicated otherwise in a credit line to the material. If material is not included in the article's Creative Commons licence and your intended use is not permitted by statutory regulation or exceeds the permitted use, you will need to obtain permission directly from the copyright holder. To view a copy of this licence, visit http://creativecommons.org/licenses/by/4.0/. The Creative Commons Public Domain Dedication waiver (http://creativecommons.org/lpublicdomain/zero/1.0/) applies to the data made available in this article, unless otherwise stated in a credit line to the data.

glaucoma patients, suggesting that the pathophysiology of glaucoma is related to perfusion of the optic nerve [8]. However, it remains unclear whether the radial peripapillary capillary (RPC) network around the optic nerve head (ONH) in the fellow eyes of unilateral RVO patients is associated with peripapillary RNFL thinning.

Optical coherence tomography angiography (OCTA) is a non-invasive method of fundus imaging that provides high-resolution depth-resolved images of the retinal layers and choroid, and quantification of vascular densities and flow. It has been used in the clinical diagnosis and treatment of multiple ocular fundus diseases, including diabetic retinopathy (DR) [9, 10], age-related macular degeneration (AMD) [11] and pathological myopia [12, 13]. Several studies have reported decreased macular vessel densities in the deep capillary plexus together with enlargement of the foveal avascular zone in both RVO and fellow eyes using OCTA [14–16]. The present study aims to investigate the peripapillary RNFL thickness and RPC density using OCTA in the fellow eyes of patients with unilateral RVO, and to analyze their relationship.

Methods

Study and subjects

This observational retrospective study was conducted in accordance with the Declaration of Helsinki. The study was approved by the Ethics Committee of The First Hospital Affiliated of Anhui Medical University. The data was retrieved from the medical records of patients with unilateral RVO who attended the First Hospital Affiliated of Anhui Medical University from December 2019 to August 2020. The diagnosis of RVO was confirmed by fundus examination, aided by fundus photography. Some patients also underwent fundus fluorescein angiography (FFA). All treatment-naive unilateral RVO patients were included whether the RVO eyes were combined with macular edema or not. Patients were excluded if they were not treatment-naive or had a history of ocular surgery, glaucoma, optic nerve diseases, or retinal diseases including DR and AMD. The fellow eyes of the unilateral RVO patients were enrolled if the examination excluded ocular disease, apart from cataract, or if there was no previous history of ocular disease.

The control group comprised patients attending our outpatient department for health screening and were age-matched to the RVO patients. Controls had no history of ocular disease and showed no evidence of ocular disease, apart from cataracts, on ophthalmological examination. One of the two eyes was randomly selected.

All patients received detailed ophthalmologic examinations, including best corrected visual acuity (BCVA), slit lamp biomicroscopy, indirect ophthalmoscopy, fundus photography, and OCTA (RTVue-XR Avanti, Optovue, Inc., Fremont, CA). BCVA was measured by the international standard logarithmic visual acuity chart and converted to logMAR visual acuity for statistical analysis.

Optical coherence tomography angiography

OCTA imaging was performed with the RTVue XR Avanti device, and associated parameters were obtained automatically using the built-in AngioAnalytic software (version 2017.1.0.151; Optovue, Inc., Fremont, CA). The 4.5×4.5 -mm scan pattern centered on the ONH was conducted in all eyes. The width of the outer ring was 1 mm, and the section was defined as peripapillary area (Fig. 1A). The vessel density of the peripapillary area was measured in the RPC segment superficial retinal layer (Fig. 1B). The thickness of the RNFL in the peripapillary area was also recorded. The color maps of RNFL thickness and RPC density are shown in Fig. 1C and D.

All the images were reviewed independently by two experienced fundus specialists (Jinguo Yu and Hua Yan). Poor images in which the scan quality index was below 5 and in which there were significant blink and motion artifacts were excluded. If automatic segmentation errors occurred, we corrected them manually.

Statistical analysis

All data were expressed as means \pm SD. The chi-square test was used to compare the sex and number of participants with hypertension in both groups. Student's *t*-test for independent samples was used to compare the age, BCVA, RNFL thickness, and RPC density between each group. Pearson's correlation analysis was used for analyzing the relationship between RNFL thickness and RPC density. *P*<0.05 was considered statistically significant.

Results

Patient characteristics

A total of 78 patients with unilateral RVO were enrolled, and 70 participants were included in the normal control group. The characteristics of the participants in both groups are shown in Table 1. There were no significant differences in the sex, age, and presence of hypertension between the two groups (P=0.56, 0.43 and 0.07, respectively). Additionally, there was no significant difference in BCVA between the fellow eyes of RVO patients and normal controls (P=0.31).

Peripapillary retinal nerve fiber layer thickness

The peripapillary RNFL thicknesses of the fellow eyes in the RVO group and normal control eyes are listed in Table 2. The average RNFL thicknesses in the RVO fellow eyes were significantly thinner than those of controls (P=0.02). Hemisphere measurement showed that the fellow eyes had thinner RNFL than controls in

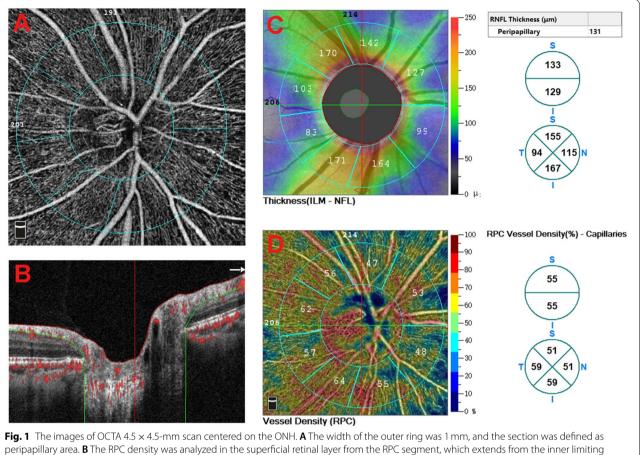

membrane to the RNFL. **C** Color map of peripapillary RNFL thickness. **D** Color map of RPC density

 $\label{eq:constraint} \textbf{Table 1} \ \mbox{Characteristics of patients with unilateral RVO and normal controls}$

Characteristics	RVO	Control	Р
Sex (male/female)	45/33	37/33	0.555
Age (years)	55.17 ± 9.32	54.04 ± 7.65	0.427
Hypertension (n)	19	9	0.07
BCVA (LogMAR)	-0.0323 ± 0.068	-0.022 ± 0.054	0.309

Table 2 Comparison of the peripapillary RNFL thicknessbetween RVO fellow eyes and normal control eyes

RNFL thickness (µm)	RVO fellow eyes	Control eyes	Р
Average	111.69 ± 10.01	115.54 ± 9.64	0.019
Superior-hemisphere	112.65 ± 10.36	114.76 ± 10.62	0.225
Inferior-hemisphere	110.51 ± 11.67	116.49 ± 10.9	0.002
Superior	138.38 ± 17.93	137.01 ± 14.68	0.614
Inferior	143.6±18.23	149.71 ± 17.52	0.04
Nasal	95.23 ± 13.82	99.36 ± 12.79	0.062
Temporal	75.13 ± 12.35	80.3 ± 10.66	0.007

inferior-hemisphere measurement (P=0.002). A similar result was found in the quadrant measurement where the RNFL of RVO fellow eyes was significantly reduced compared to controls in both the inferior and temporal quadrants (P=0.04 and 0.01, respectively).

Radial peripapillary capillary density

The RPC densities of the fellow eyes in the RVO group compared to the controls are shown in Table 3. The average vessel density of the fellow eyes was significantly lower than that of the controls (P=0.03). In the hemisphere measurement, the RVO fellow eyes showed significantly lower vessel densities than controls in the inferior-hemisphere measurement (P=0.02) and the same trend in the quadrant measurement in both the nasal and temporal quadrants (P=0.03 and 0.02, respectively).

OCTA parameters in the fellow eyes of BRVO and CRVO, and control eyes

The fellow eyes of the RVO patients were divided into two subgroups, BRVO fellow eyes (n=46) and CRVO

Table 3 Comparison of the RPC density between RVO fellow eyes and normal control eyes

RPC density (%)	RVO fellow eyes	Control eyes	Р
Average	52.45 ± 2.74	53.44 ± 2.6	0.026
Superior-hemisphere	52.73 ± 2.97	53.43 ± 3.02	0.16
Inferior-hemisphere	52.28 ± 2.92	53.36 ± 2.5	0.017
Superior	54.03 ± 4.44	53.8 ± 3.34	0.718
Inferior	55.26 ± 3.48	55.77 ± 3.6	0.384
Nasal	48.35 ± 3.79	49.67 ± 3.39	0.028
Temporal	53.78 ± 4.68	55.41 ± 3.79	0.022

fellow eyes (n=32). The OCTA parameters including peripapillary RNFL thickness and RPC density are shown in Table 4, and they were compared with normal controls, respectively. The RNFL thicknesses were significantly thinner than controls in BRVO fellow eyes in average, inferior-hemisphere, nasal quadrant and temporal quadrant measurements (P = 0.039, 0.007, 0.03 and 0.006, respectively), and in CRVO fellow eyes in inferiorhemisphere (P=0.013). The RPC densities were significantly lower than controls in BRVO fellow eyes in nasal quadrant (P=0.019), and in CRVO fellow eyes in average, superior-hemisphere, inferior-hemisphere and temporal quadrant measurements (P = 0.014, 0.03, 0.027 and 0.002, respectively). However, there were no significant differences between the BRVO fellow eyes and CRVO fellow eyes.

Correlation between peripapillary RNFL thickness and RPC density

The results of the correlation analyses between peripapillary RNFL thickness and RPC density in the average, hemisphere, and quadrant measurements are shown in Fig. 2. The average peripapillary RNFL thickness and RPC density showed a significant positive correlation (r=0.49, P<0.001). Strong correlations were also found in the hemisphere measurements in both the superior and inferior hemisphere (r=0.44, P<0.001; r=0.55, P<0.001, respectively). In the quadrant measurement, peripapillary RNFL thickness showed significant positive correlations with RPC density in all four quadrants (superior quadrant r=0.52, P<0.001; inferior quadrant r=0.39, P<0.001; nasal quadrant r=0.55, P<0.001; temporal quadrant r=0.61, P<0.001).

Discussion

In the study, we found that in the fellow eyes of unilateral RVO patients, there was a significant decrease in the peripapillary RNFL thickness in the average, inferiorhemisphere, inferior quadrant, and temporal quadrant, which is consistent with the previous study [7] and the change is similar to that seen in glaucoma. Lopilly Park et al. reported that glaucoma in the fellow eyes of patients with unilateral BRVO progressed more rapidly compared with glaucoma patients without RVO [17], suggesting the presence of a similar vascular abnormality in both diseases [18–20]. In the present study, therefore, we further evaluated the RPC network in RVO patients' fellow eyes using OCTA and analyzed whether it was associated with RNFL thinning.

OCTA is a novel technique that combines en face OCT reconstruction with motion contrast processing to show the vasculature of the retina and choroid in various layers. The movement of erythrocytes within the blood vessels is detected with the SSADA algorithm, generating images of the perfused vessels in a rapid, noninvasive, and repeatable manner [21]. A limitation of OCTA, however, is an inability to provide information on dynamic blood flow and vascular leakage information, as is provided by conventional FFA. Currently, both macular and ONH capillaries can be visualized using the SSADA algorithm. There are many studies analyzing the status of vascular perfusion in macular and ONH in various conditions via OCTA [10, 22, 23].

Microvascular changes are visible in both deep and superficial capillary networks of the retina in RVO eyes using OCTA, such as non-perfusion areas, vascular tortuosity, capillary engorgement, and formation of collateral vessels [14, 15, 24]. Some groups also have assessed macular microvascular changes in the fellow eyes of unilateral RVO patients via OCTA [15, 16], and the results demonstrated the vessel densities in both deep and superficial capillary plexus were decreased, especially the deep capillary plexus. Isolated deep retinal capillary ischaemia was also found in both RVO eyes and their fellow eyes [25]. The status of choriocapillaris in RVO fellow eyes has also been studied via OCTA, and the results showed a substantial decrease of perfusion in choriocapillaris [26, 27]. However, the retinal microvasculature in the ONH of RVO patients has rarely been studied via OCTA. To the best of our knowledge, there are only two studies. Shin et al. used the Cirrus HD-OCT 5000 with AngioPlex device to evaluate peripapillary microvascular parameters, and they found that the peripapillary vessel density and perfusion density as well as RNFL thickness were decreased in RVO fellow eyes [28]. In addition to this, Ozcaliskan et al. also used the Cirrus HD-OCT 5000 with AngioPlex device to assess macular microvasculature and RPC plexus in RVO fellow eyes, and they concluded that the presence of RVO might be related to retinal microvasculature changes in both the macular and peripapillary regions of the fellow eyes [29]. In our study, RPC density was evaluated using a different

Measurements	RNFL thickness (µm)	(mu)					RPC density (%)	(9)				
	Control eyes	BRVO fellow eyes	CRVO fellow eyes	Ъ1	P2	ЪЗ	Control eyes	BRVO fellow eyes	CRVO fellow eyes P1	P1	P2	P3
Average	115.54 土 9.64	15.54 土 9.64 111.59 土 10.47	111.84 土 9.48	0.039	0.074	0.912	53.44 土 2.6	52.73 ± 2.76	52.04 ± 2.71	0.167	0.014	0.272
Superior-hemisphere		114.76 土 10.62 112.67 土 10.64	112.63 土 10.11	0.304	0.342	0.984	53.43 土 3.02	53.23 土 2.91	52.03 土 2.97	0.719	0.03	0.079
Inferior-hemisphere	116.49 土 10.9	110.41 土 12.56	110.66 土 10.44	0.007	0.013	0.929	53.36 ± 2.5	52.38 土 3.11	52.13 土 2.68	0.062	0.027	0.722
Superior	137.01 土 14.68	139.8 土 17.49	136.34 土 18.62	0.356	0.845	0.405	53.8 土 3.34	54.55 土 4.56	53.28 土 4.21	0.338	0.505	0.215
Inferior	149.71 土 17.52	143.7 土 19.6	143.47 土 16.36	0.087	0.091	0.957	55.78 土 3.6	55.27 ± 3.55	55.25 土 3.45	0.463	0.493	0.979
Nasal	99.36 土 12.79	93.74 土 14.37	93.38 土 14.37	0.03	0.471	0.256	49.67 土 3.39	48.03 土 3.95	48.81 土 3.55	0.019	0.245	0.375
Temporal	80.3 土 10.66	75.02 土 8.48	74.97 土 16.71	0.006	0.105	0.987	55.41 土 3.79	54.41 土 3.58	52.41 土 5.45	0.157	0.002	0.053

es
e A
he BRVO fellow eyes, CRVO fellow eyes and control eyes
anc
eyes
fellow
RVO
Ú,
eyes
BRVO fellow
) fé
BRVC
n the
. <u> </u>
neters in t
paran
le 4 OCTA parameters in the BRV
4
Table 4

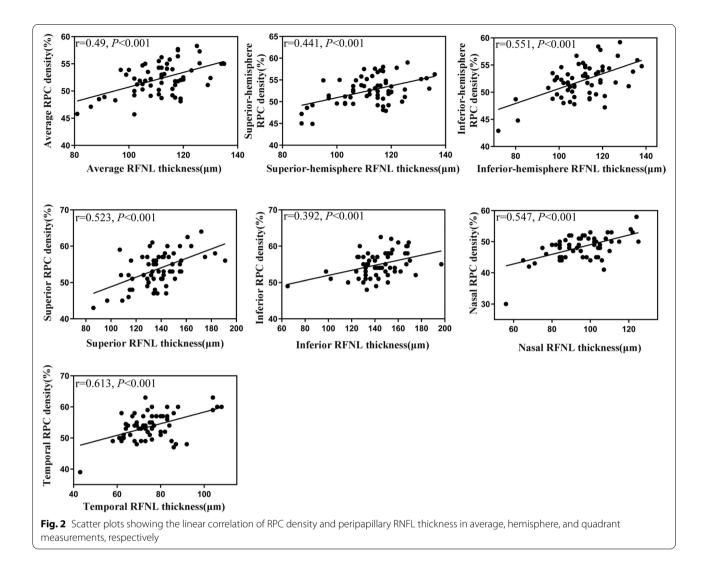

OCTA devices (AngioVue RTVue XR Avanti), and consistent with the two studies, we found lower RPC densities in the fellow eyes than in normal controls in the average, inferior-hemisphere, nasal quadrant, and temporal quadrant measurements, similar to the decreases observed in RNFL thinning. Combined with the previous researches and our study, we concluded that both retinal and choroidal microvascular changes in RVO eyes as well as their fellow eyes, and the alteration may appear before RVO occurs. Various systemic diseases are considered as risk factors of RVO, including hypertension, diabetes, hyperlipidemia, and arteriosclerosis [1, 2]. The study results further conform the link between systemic risk factors and RVO, which can simultaneously affect both eyes.

However, the study of Adhi et al. showed decreased macular vessel perfusion of deep retinal plexus and vessel tortuosity were observed more frequently in the CRVO fellow eyes than BRVO fellow eyes, and the FAZ area was larger in CRVO fellow eyes than BRVO fellow eyes [15]. We are confused with these results, which may demonstrate the existence of local factors. Thus, subgroup analysis was done further, and the results showed no significant differences in all parameters between the BRVO fellow eyes and CRVO fellow eyes. Additionally, the OCTA parameters of BRVO fellow eyes and CRVO fellow eyes were also compared with control eyes, respectively, and the change trends were similar to that of whole RVO fellow eyes. This may demonstrate the possibility of local factors affecting the retinal microcirculation in RVO fellow eyes is very small, and the study results of Adhi et al. maybe due to the different severity of systemic risk factors in patients with BRVO and CRVO. RPCs form a special capillary network, located within the RNFL and most prominent in the arcuate RNFL region. Histological and clinical examinations have shown that the RPC network may be, to some degree, responsible for RNFL nourishment around the ONH in normal eyes [30–32]. Additionally, the size of the RPC network has been shown to be correlated with RNFL in various conditions, including glaucoma, DR, and non-arteritic anterior ischemic optic neuropathy [10, 11, 28, 33, 34]. Thus, we further analyzed the association between RPC density and RNFL thickness using different measurements. The results showed significant positive correlations for all measurements, suggesting that the reduction in RPC density may contribute to peripapillary RNFL thinning in the fellow eyes of unilateral RVO patients. In other words, the changes of RPC microcirculation lead to structural changes in RVO fellow eyes.

Our study has some limitations. The RPC was detected at 8.5 mm from the ONH edge on the temporal side using OCTA [30]. Thus, the small scan window $(4.5 \times 4.5 \text{ mm})$ just allows analysis of a limited area of the RPC, without reflecting more peripheral changes, and a larger measurement area is better. Additionally, while elevated intraocular pressure (IOP) is an important contributor to RNFL thinning, it was not detected in every subject. Thus, the influence of IOP on RNFL thinning cannot be excluded, suggesting further investigation.

In conclusion, the present study demonstrated a reduction in the regional RPC density in the fellow eyes of unilateral RVO patients., which may contribute to the peripapillary RNFL thinning in the corresponding region. This may further confirm the effect of systemic risk factors on RVO, leading to changes of retinal microcirculation in both eyes of patients with unilateral RVO. The study also showed the potential for OCTA in the detection of previous occlusive disease or early pathological changes indicative of future occurrence. Future longitudinal studies with more patients are required to help understand the pathophysiology and natural progression of RVO and guide the clinical application of OCTA.

Abbreviations

RVO: Retinal vein occlusion; CRVO: Central retinal vein occlusion; BRVO: Branch retinal vein occlusion; RNFL: Retinal nerve fiber layer; RPC: Radial peripapillary capillary; ONH: Optic nerve head; OCTA: Optical coherence tomography angiography; DR: Diabetic retinopathy; AMD: Age-related macular degeneration; FAZ: Foveal avascular zone; FFA: Fundus fluorescein angiography; BCVA: Best corrected visual acuity.

Acknowledgements

None.

Authors' contributions

All authors contributed to the study conception and design. Data collection and analysis were performed by Lingling Fan, Xiaomei Sun, Yazhou Zhu and Jinguo Yu. The first draft of the manuscript was written by Lingling Fan. All authors read and approved the final manuscript.

Funding

The study was supported by the Youth Project of Anhui Natural Science Foundation (1908085QH381), the National Natural Science Foundation of China (81830026), the Natural Science Foundation of Tianjin (18ZXDBSY00030) and the Natural Science Foundation of Tianjin (Beijing-Tianjin-Hebei Special Program, 19JCZDJC64300).

Availability of data and materials

The datasets used and analyzed during the present study are available from the corresponding author on reasonable request.

Declarations

Ethics approval and consent to participate

This study followed the tenets of the Declaration of Helsinki and was approved by the Ethics Committee of The First Hospital Affiliated of Anhui Medical University. Written informed consents were obtained from all participants.

Consent for publication

All the patients included in this study gave written informed consent for their personal or clinical details along with any identifying images to be published in this study.

Competing interests

The authors declare that they have no competing interests.

Author details

¹Department of Ophthalmology, The First Affiliated Hospital of Anhui Medical University, Hefei, Anhui, China. ²Department of Ophthalmology, Tianjin Medical University General Hospital, No. 154, Anshan Road, Tianjin 300052, China.

Received: 18 May 2021 Accepted: 19 November 2021 Published online: 27 December 2021

References

- MacDonald D. The ABCs of RVO: a review of retinal venous occlusion. Clin Exp Optom. 2014;97(4):311–23.
- 2. Ho M, Liu DTL, Lam DSC, Jonas JB. Retinal vein occlusions, from basics to the latest treatment. Retina. 2016;36(3):432–48.
- 3. Yin X, Li J, Zhang B, Peirong L. Association of glaucoma with risk of retinal vein occlusion: a meta-analysis. Acta Ophthalmol. 2019;97(7):652–9.
- Na KI, Jeoung JW, Kim YK, Lee WJ, Park KH. Incidence of retinal vein occlusion in open-angle glaucoma: a nationwide, population-based study using the Korean Health Insurance Review and Assessment Database. Clin Exp Ophthalmol. 2018;46(6):637–44.
- Xu K, Wu L, Ma Z, Liu Y, Qian F. Primary angle closure and primary angle closure glaucoma in retinal vein occlusion. Acta Ophthalmol. 2019;97(3):e364–72.
- Na KI, Jeoung JW, Kim YK, Lee WJ, Park KH. Incidence of open-angle glaucoma in newly diagnosed retinal vein occlusion: a nationwide population-based study. J Glaucoma. 2019;28(2):111–8.
- Kim MJ, Woo SJ, Park KH, Kim T-W. Retinal nerve fiber layer thickness is decreased in the fellow eyes of patients with unilateral retinal vein occlusion. Ophthalmology. 2011;118(4):706–10.
- Scripsema NK, Garcia PM, Bavier RD, Chui TY, Krawitz BD, Mo S, et al. Optical coherence tomography angiography analysis of perfused peripapillary capillaries in primary open-angle glaucoma and normal-tension glaucoma. Invest Ophthalmol Vis Sci. 2016;57(9):OCT611–20.
- Tey KY, Teo K, Tan ACS, Devarajan K, Tan B, Tan J, et al. Optical coherence tomography angiography in diabetic retinopathy: a review of current applications. Eye Vis (Lond). 2019;6:37.
- Vujosevic S, Muraca A, Gatti V, Masoero L, Brambilla M, Cannillo B, et al. Peripapillary microvascular and neural changes in diabetes mellitus: an OCT-angiography study. Invest Ophthalmol Vis Sci. 2018;59(12):5074–81.
- Schneider EW, Fowler SC. Optical coherence tomography angiography in the management of age-related macular degeneration. Curr Opin Ophthalmol. 2018;29(3):217–25.

- He J, Chen Q, Yin Y, Zhou H, Fan Y, Zhu J, et al. Association between retinal microvasculature and optic disc alterations in high myopia. Eye (Lond). 2019;33(9):1494–503.
- Querques G, Corvi F, Querques L, Souied EH, Bandello F. Optical coherence tomography angiography of choroidal neovascularization secondary to pathologic myopia. Dev Ophthalmol. 2016;56:101–6.
- Samara WA, Shahlaee A, Sridhar J, Khan MA, Ho AC, Hsu J. Quantitative optical coherence tomography angiography features and visual function in eyes with branch retinal vein occlusion. Am J Ophthalmol. 2016;166:76–83.
- 15. Adhi M, Bonini Filho MA, Louzada RN, Kuehlewein L, de Carlo TE, Baumal CR, et al. Retinal capillary network and foveal avascular zone in eyes with vein occlusion and fellow eyes analyzed with optical coherence tomography angiography. Invest Ophthalmol Vis Sci. 2016;57(9):OCT486–94.
- Wang Q, Chan SY, Yan Y, Yang J, Zhou W, Jonas JB, et al. Optical coherence tomography angiography in retinal vein occlusions. Graefes Arch Clin Exp Ophthalmol. 2018;256(9):1615–22.
- 17. Park H-YL, Jeon S, Lee MY, Park CK. Glaucoma progression in the unaffected fellow eye of glaucoma patients who developed unilateral branch retinal vein occlusion. Am J Ophthalmol. 2017;175:194–200.
- Choi J, Kim KH, Jeong J, Cho H-S, Lee CH, Kook MS. Circadian fluctuation of mean ocular perfusion pressure is a consistent risk factor for normaltension glaucoma. Invest Ophthalmol Vis Sci. 2007;48(1):104–11.
- Choi J, Jeong J, Cho HS, Kook MS. Effect of nocturnal blood pressure reduction on circadian fluctuation of mean ocular perfusion pressure: a risk factor for normal tension glaucoma. Invest Ophthalmol Vis Sci. 2006;47(3):831–6.
- Bonomi L, Marchini G, Marraffa M, Bernardi P, Morbio R, Varotto A. Vascular risk factors for primary open angle glaucoma: the Egna-Neumarkt study. Ophthalmology. 2000;107(7):1287–93.
- Huang D, Jia Y, Gao SS, Lumbroso B, Rispoli M. Optical coherence tomography angiography using the optovue device. Dev Ophthalmol. 2016;56:6–12.
- 22. Chalam KV, Sambhav K. Optical coherence tomography angiography in retinal diseases. J Ophthalmic Vis Res. 2016;11(1):84–92.
- Sambhav K, Grover S, Chalam KV. The application of optical coherence tomography angiography in retinal diseases. Surv Ophthalmol. 2017;62(6):838–66.
- Tsai G, Banaee T, Conti FF, Singh RP. Optical coherence tomography angiography in eyes with retinal vein occlusion. J Ophthalmic Vis Res. 2018;13(3):315–32.
- Maltsev DS, Kulikov AN, Burnasheva MA, Chhablani J. Prevalence of resolved paracentral acute middle maculopathy lesions in fellow eyes of patients with unilateral retinal vein occlusion. Acta Ophthalmol. 2020;98(1):e22–8.
- 26. Aribas YK, Hondur AM, Tezel TH. Choroidal vascularity index and choriocapillary changes in retinal vein occlusions. Graefes Arch Clin Exp Ophthalmol. 2020;258(11):2389–97.
- Maltsev DS, Kulikov AN, Kazak AA, Burnasheva MA. Status of Choriocapillaris in fellow eyes of patients with unilateral retinal vein occlusions. Ophthalmic Surg Lasers Imaging Retina. 2021;52(1):23–8.
- Shin Y-I, Nam KY, Lee SE, Lim H-B, Lee MW, Jo Y-J, et al. Changes in peripapillary microvasculature and retinal thickness in the fellow eyes of patients with unilateral retinal vein occlusion: an OCTA study. Invest Ophthalmol Vis Sci. 2019;60(2):823–9.
- Ozcaliskan S, Ozcan Y. Quantitative assessment of macular microvasculature and radial peripapillary capillary plexus in the fellow eyes of patients with retinal vein occlusion using OCT angiography. J Fr Ophtalmol. 2020;S0181-5512(20):30367–3.
- Mansoori T, Sivaswamy J, Gamalapati JS, Balakrishna N. Topography and correlation of radial peripapillary capillary density network with retinal nerve fibre layer thickness. Int Ophthalmol. 2018;38(3):967–74.
- Yu PK, Cringle SJ, Yu D-Y. Correlation between the radial peripapillary capillaries and the retinal nerve fibre layer in the normal human retina. Exp Eye Res. 2014;129:83–92.
- Falavarjani KG, Shenazandi H, Naseri D, Anvari P, Sedaghat A, Hashemi M, et al. Correlation of optic disc morphometry and optic disc microvasculature assessed with optical coherence tomography angiography. Can J Ophthalmol. 2018;53(6):595–9.
- Mansoori T, Balakrishna N. Peripapillary vessel density and retinal nerve fiber layer thickness in patients with unilateral primary angle closure glaucoma with superior hemifield defect. Curr Glaucoma Pract. 2019;13(1):21–7.

 Wright Mayes E, Cole ED, Dang S, Novais EA, Vuong L, Mendoza-Santiesteban C, et al. Optical coherence tomography angiography in nonarteritic anterior ischemic optic neuropathy. J Neuroophthalmol. 2017;37(4):358–64.

Publisher's Note

Springer Nature remains neutral with regard to jurisdictional claims in published maps and institutional affiliations.

Ready to submit your research? Choose BMC and benefit from:

- fast, convenient online submission
- thorough peer review by experienced researchers in your field
- rapid publication on acceptance
- support for research data, including large and complex data types
- gold Open Access which fosters wider collaboration and increased citations
- maximum visibility for your research: over 100M website views per year

At BMC, research is always in progress.

Learn more biomedcentral.com/submissions

