CASE REPORT Open Access

Check for updates

Punctate inner choroidopathy immediately after COVID-19 infection: a case report

Manabu Miyata*, Sotaro Ooto and Yuki Muraoka

Abstract

Background: Punctate inner choroidopathy (PIC) is a rare idiopathic inflammatory multifocal chorioretinopathy. Although the etiology of PIC is unknown, it is proposed to be an autoimmune disease that arises in the context of polygenic susceptibility triggered by an environmental stimulus, such as infection. We reported a case of PIC immediately after COVID-19 infection.

Case presentation: A 25-year-old woman complained of blurred vision in the right eye six days after the symptoms of COVID-19 infection first appeared. The patient visited our hospital and underwent comprehensive ophthalmological examination 18 days after the initial COVID-19 symptoms. Based on the characteristic fundus features observed with multimodal imaging, retinal specialists made a diagnosis of PIC. The patient was affected with high myopia. As her general COVID-19 symptoms disappeared, the patient was prescribed oral prednisolone 30 mg/day for 14 days to treat PIC. Fundus abnormality decreased and her ocular symptoms improved. No side effects were observed, including the recurrence of general COVID-19 symptoms.

Conclusion: We experienced an extremely rare case of PIC immediately after COVID-19 infection and showed the potential safety and effectiveness of oral prednisolone in treating PIC in the active phase after the disappearance of the general COVID-19 infection symptoms.

Keywords: COVID-19, Oral prednisolone, Punctate inner choroidopathy

Background

Punctate inner choroidopathy (PIC), first described by Watzki in 1984 [1], is a rare idiopathic inflammatory multifocal chorioretinopathy that most commonly affects young myopic women [2]. Although the etiology of PIC is unknown, it is proposed to be an autoimmune disease that arises in the context of polygenic susceptibility triggered by an environmental stimulus, such as infection, immunization, or stress [2]. A recent case report showed a young Caucasian woman with bilateral recurrent PIC 3 weeks after COVID-19 infection [3]. We describe the

case of a young Asian woman with new-onset PIC 6 days after the symptoms of COVID-19 infection.

Case presentation

A 25-year-old woman complained of blurred vision in the right eye six days after the symptoms of COVID-19 infection, i.e., fever, first appeared. The infection was diagnosed by reverse transcriptase polymerase chain reaction. Previous medical history included a neurosurgical procedure to treat Moyamoya disease by anastomosis of the left superficial temporal artery and left middle cerebral artery performed at 18 years of age.

The patient visited our hospital and underwent comprehensive ophthalmological examination 18 days after the initial COVID-19 symptoms. Color fundus photography revealed multifocal, small, yellow-white spots in the extrafovea (Fig. 1A). Fundus autofluorescence

Department of Ophthalmology and Visual Sciences, Kyoto University Graduate School of Medicine, Shogoin Kawahara-cho 54, Sakyo-ku, Kyoto 606-8507, Japan



© The Author(s) 2022. **Open Access** This article is licensed under a Creative Commons Attribution 4.0 International License, which permits use, sharing, adaptation, distribution and reproduction in any medium or format, as long as you give appropriate credit to the original author(s) and the source, provide a link to the Creative Commons licence, and indicate if changes were made. The images or other third party material in this article are included in the article's Creative Commons licence, unless indicated otherwise in a credit line to the material. If material is not included in the article's Creative Commons licence and your intended use is not permitted by statutory regulation or exceeds the permitted use, you will need to obtain permission directly from the copyright holder. To view a copy of this licence, visit http://creativecommons.org/licenses/by/4.0/. The Creative Commons Public Domain Dedication waiver (http://creativecommons.org/publicdomain/zero/1.0/) applies to the data made available in this article, unless otherwise stated in a credit line to the data.

^{*}Correspondence: miyatam@kuhp.kyoto-u.ac.jp

Miyata et al. BMC Ophthalmology (2022) 22:297 Page 2 of 5

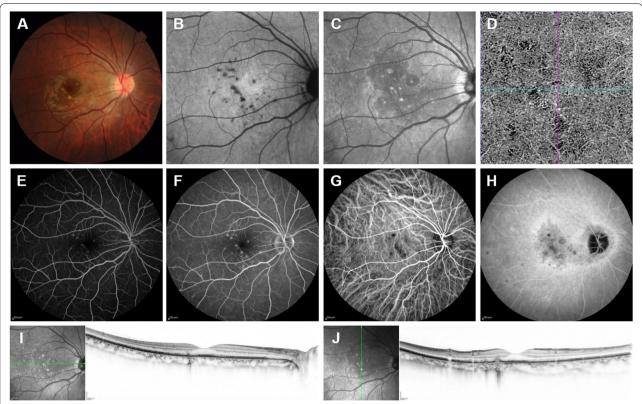

Fig. 1 Multimodal fundus images in active phase. **A** A color fundus photograph shows multifocal, small, yellow-white spots in the extrafovea. **B** A fundus autofluorescence image shows punctate hypo-autofluorescent lesions. **C** A fundus infrared image shows punctate hypor-reflective lesions and a relatively broad area of hypo-reflective lesions around them. **D** An optical coherence tomography (OCT) angiography image of a 3 × 3 mm² section of the outer retina to the choriocapillaris layer shows several deficits of the choriocapillaris compatible with focal ischemic areas and no relevant choroidal neovascularization. **E**, **F** Fluorescent fundus angiography images obtained at early (17 s) and late phases (15 min 13 s) show impregnation of the dye with staining phenomena and their increase in intensity without leakage phenomena, respectively. **G**, **H** Indocyanine green fundus angiography images obtained at early (17 s) and late phases (15 min 13 s) show macular hypo-cyanescent lesions and clarity of their margins, respectively. **I**, **J** Horizontal- and vertical-scan OCT images through the fovea show focal elevation of the retinal pigment epithelium (RPE) and breakthrough of the RPE with the accumulation of parafoveal subretinal hyperreflective material, referable to inflammatory elements, respectively. Infrared images, indicating scan line, showed multiple hyperreflective spots

showed hypo-autofluorescent punctate lesions (Fig. 1B), and a fundus infrared image showed punctate hyper-reflective lesions surrounded by a relatively broad area of hypo-reflective lesions (Fig. 1C). Optical coherence tomography (OCT) angiography of the outer retina to the choriocapillaris layer showed several deficits of the choriocapillaris compatible with focal ischemic areas and no relevant choroidal neovascularization (CNV, Fig. 1D). Punctate hyper-fluorescent lesions were observed on fluorescein fundus angiography (Fig. 1E and F). Indocyanine green fundus angiography showed choroidal hypo-cyanescent lesions and slightly hypo-cyanescent lesions (Fig. 1G and H). OCT revealed focal elevation of the retinal pigment epithelium (RPE) and breakthrough of the RPE with the accumulation of parafoveal subretinal hyperreflective material, referable to inflammatory elements, respectively (Fig. 1I and J). Furthermore, there was no vitreous cell on OCT images. Slit-lamp biomicroscopy revealed no cell in the anterior chamber. Based on these characteristic fundus features observed with multimodal imaging, retinal specialists made a diagnosis of PIC. The case was classified as stage III, based on the staging described by Zhang, et al. [4]. The patient was affected with high myopia (axial length, 27.71 mm; refractive error in spherical equivalence, – 9.25 diopters in the right eye).

As her general COVID-19 symptoms disappeared, the patient was prescribed oral prednisolone 30 mg/day for 14 days to treat PIC. Fundus abnormality decreased and her ocular symptoms improved (Fig. 2). We subsequently reduced oral prednisolone to 15 mg/day for the next 14 days, and to 5 mg/day for the next 28 days. No side effects were

Miyata et al. BMC Ophthalmology (2022) 22:297 Page 3 of 5

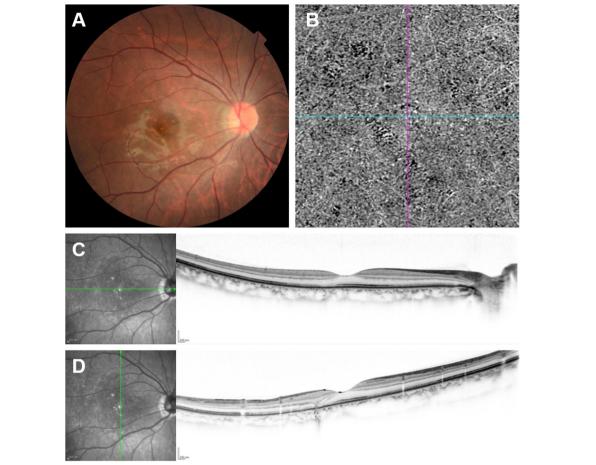

Fig. 2 Multimodal fundus images 2 weeks after initiating oral prednisolone. **A** A color fundus photograph shows fading of the multiple yellow-white spots. **B** Optical coherence tomography (OCT) angiography of a 3 × 3 mm² section at the outer retina to the choriocapillaris layer shows reduction in the area of deficits of the choriocapillaris. Choroidal neovascularization was not observed. **C** A horizontal-scan OCT image showed that a focal elevation of the retinal pigment epithelium (RPE) disappeared. However, outer retinal damage was persistent at the lesion. An infrared image, indicating scan line, shows reduction in the number of hyperreflective spots. **D** A vertical-scan OCT image reveals the disappearance of the smaller focal elevation of the RPE. Although the bigger focal elevation remained, it became smaller. Outer retinal damage was persistent at these lesions

observed, including the recurrence of general COVID-19 symptoms.

Discussion and conclusions

To the best of our knowledge, this is the first report of a young female patient affected with high myopia and unilateral new-onset PIC associated with COVID-19 infection. A previous report showed unilateral multifocal choroiditis in a COVID-19 positive patient [5]. Multifocal choroiditis and PIC have been included under the umbrella term of "white spot syndromes." Eyes with PIC have scarring mostly in the posterior pole and little to no vitreous inflammation. They generally have a good visual prognosis unless CNV develops. However, eyes with multifocal choroiditis have vitreous inflammation,

scarring mostly in the mid-peripheral retina [6]. Therefore, we diagnosed our case as PIC.

A recent case report showed a 29-year Caucasian woman with bilateral PIC recurrence three weeks after COVID-19 infection [3]. She was affected with bilateral PIC complicated by secondary CNV in the left eye two years before the recurrence. The disease was in a clinically quiescent phase for two years. However, COVID-19 infection could have been a trigger for PIC recurrence. The etiology of white spot syndromes, including PIC, was proposed to be autoimmune disease [2]. Therefore, our case has the necessity for a further follow-up.

Further, few case reports have shown other types of choroiditis and retinitis following not only COVID-19 infection but also vaccination. Acute macular Miyata et al. BMC Ophthalmology

neuroretinopathy occurred in a 71-year-old woman 14 days after COVID-19 infection [7] and in a 27-year-old woman two days after administration of the COVID-19 vaccine [8]. Furthermore, multiple evanescent white dot syndrome occurred in a 17-year-old man two months and ten days after COVID-19 infection [9] and in a 30-year-old woman three days after the second dose of the COVID-19 vaccine [10]. Serpiginous choroiditis occurred in a 41-year-old woman after COVID-19 infection [11]. Aforementioned multifocal choroiditis was reported in a 34-year-old man one week after the second dose of the COVID-19 vaccine [12]. Hence, both COVID-19 infection and vaccination may be rarely associated with autoimmune choroiditis or retinitis.

There is no literature to show treatment of PIC in the active phase, to our knowledge. Hence, we conventionally initiate 2-week oral prednisolone treatment of 30 mg/day and reduce it in accordance with disease status. This treatment was effective in this case, similar to the findings of a previous case report of PIC with CNV [13]. The report commented that oral steroid administration in PIC may help improve vision more rapidly. Our case revealed subjective visual improvement and no CNV occurrence after oral prednisolone without general side effects.

This report has some limitations. First, the temporal relationship between PIC and COVID-19 infection could be by chance. However, PIC is proposed to be an autoimmune disease caused by an infection. Since COVID-19 infection is reported to correlate with the autoimmunity markers [14], we considered that COVID-19 infection may have affected her immunity and induced PIC as the blurred vision occurred because six days after the general COVID-19 symptoms appeared. Second, there was no comparison between the administration of oral prednisolone and the natural course. PIC might spontaneously resolve. However, no side effects of prednisolone appeared in this case; this would be a significant finding.

In conclusion, we experienced an extremely rare case of PIC and showed the potential safety and effectiveness of oral prednisolone in treating PIC in the active phase after the disappearance of COVID-19 infection symptoms.

Abbreviations

CNV: Choroidal neovascularization; OCT: Optical coherence tomography; PIC: Punctate inner choroidopathy; RPE: Retinal pigment epithelium.

Acknowledgements

Not applicable.

Authors' contributions

MM acquired and interpreted the patient data and wrote the original draft. SO and YM interpreted the patient data. All authors reviewed and edited the manuscript. All authors read and approved the final manuscript.

Funding

This work was supported in part by a grant-in-aid for scientific research (no. 21K09716) from the Japan Society for the Promotion of Science (Tokyo, Japan). This organization had no role in the design or conduct of this research.

Availability of data and materials

All relevant findings in the patient describe here are included in this report.

Declarations

Ethics approval and consent to participate

The ethics committee of Kyoto University Graduate School of Medicine (Kyoto, Japan) approved this study. All study protocols adhered to the tenets of the Declaration of Helsinki. We explained the nature of the study and the possible risks and benefits of participation to all study candidates, who agreed to participate, provided written informed consent.

Consent for publication

The patient provided written informed consent to publish this information.

Competing interests

The authors declare that they have no competing interests.

Received: 31 March 2022 Accepted: 29 June 2022 Published online: 07 July 2022

References

- Watzke RC, Packer AJ, Folk JC, Benson WE, Burgess D, Ober RR. Punctate inner choroidopathy. Am J Ophthalmol. 1984;98(5):572–84.
- Ahnood D, Madhusudhan S, Tsaloumas MD, Waheed NK, Keane PA, Denniston AK. Punctate inner choroidopathy: a review. Surv Ophthalmol. 2017;62(2):113–26.
- 3. Nicolai M, Carpenè MJ, Lassandro NV, Pelliccioni P, Pirani V, Franceschi A, Mariotti C. Punctate inner choroidopathy reactivation following COVID-19: a case report. Eur J Ophthalmol. 2021;3(1120672121102875 0):11206721211028750.
- Zhang X, Zuo C, Li M, Chen H, Huang S, Wen F. Spectral-domain optical coherence tomographic findings at each stage of punctate inner choroidopathy. Ophthalmology. 2013;120(12):2678–83.
- de Souza EC, de Campos VE, Duker JS. Atypical unilateral multifocal choroiditis in a COVID-19 positive patient. Am J Ophthalmol Case Rep. 2021;22:101034. https://doi.org/10.1016/j.ajoc.2021.101034Epub 2021 Feb 19.
- Kedhar SR, Thorne JE, Wittenberg S, Dunn JP, Jabs DA. Multifocal choroiditis with panuveitis and punctate inner choroidopathy: comparison of clinical characteristics at presentation. Retina. 2007;27(9):1174–9.
- Aidar MN, Gomes TM, de Almeida MZH, de Andrade EP, Serracarbassa PD. Low visual acuity due to acute macular neuroretinopathy associated with COVID-19: a case report. Am J Case Rep. 2021;22:e931169. https://doi.org/10.12659/AJCR.931169.
- Bøhler AD, Strøm ME, Sandvig KU, Moe MC, Jørstad ØK. Acute macular neuroretinopathy following COVID-19 vaccination. Eye. 2022;36(3):644–5.
- Jain A, Shilpa IN, Biswas J. Multiple evanescent white dot syndrome following SARS-CoV-2 infection - a case report. Indian J Ophthalmol. 2022;70(4):1418–20. https://doi.org/10.4103/ijo.IJO 3093 21.
- Inagawa S, Onda M, Miyase T, Murase S, Murase H, Mochizuki K, Sakaguchi H. Multiple evanescent white dot syndrome following vaccination for COVID-19: a case report. Medicine (Baltimore). 2022;101(2):0000000000028582.
- 11. Providência J, Fonseca C, Henriques F, Proença R. Serpiginous choroiditis presenting after SARS-CoV-2 infection: a new immunological trigger? Eur J Ophthalmol. 2022;32(1):2.
- 12. Goyal M, Murthy SI, Annum S. Bilateral multifocal choroiditis following COVID-19 vaccination. Ocul Immunol Inflamm. 2021;29(4):753–7.

- 13. Levy J, Shneck M, Klemperer I, Lifshitz T. Punctate inner choroidopathy: resolution after oral steroid treatment and review of the literature. Can J Ophthalmol. 2005;40(5):605–8.
- Sacchi MC, Tamiazzo S, Stobbione P, Agatea L, De Gaspari P, Stecca A, Lauritano EC, Roveta A, Tozzoli R, Guaschino R, et al. SARS-CoV-2 infection as a trigger of autoimmune response. Clin Transl Sci. 2021;14(3):898–907.

Publisher's Note

Springer Nature remains neutral with regard to jurisdictional claims in published maps and institutional affiliations.

Ready to submit your research? Choose BMC and benefit from:

- fast, convenient online submission
- $\bullet\,$ thorough peer review by experienced researchers in your field
- rapid publication on acceptance
- support for research data, including large and complex data types
- gold Open Access which fosters wider collaboration and increased citations
- $\bullet\,\,$ maximum visibility for your research: over 100M website views per year

At BMC, research is always in progress.

Learn more biomedcentral.com/submissions

