CASE REPORT Open Access



Yokoyama procedure for cyclic strabismus with axial high myopia:a case report

Min Ran¹, Kun-ming Cui¹, Yin Li¹ and Xiu-sheng Song^{1*}

Abstract

Background It is a very rare form of ocular motility characterized by alternating strabismus and orthotropia. We report a patient with a 48-h cycle of esohypotropia associated with axial high myopia that resolved by Yokoyama procedure.

Case presentation A 43-year-old female patient who underwent left medial rectus muscle recession and lateral rectus muscle resection elsewhere due to highly myopic strabismus 2 years ago. The patient experienced a recurrence of left esohypotropia 12 months after undergoing surgery, exhibiting a 48-hour cycle. The cycle is one full day of esohypotropia and one day of orthotropia. The patient exhibited a case of high myopia in the left eye, characterized by a diopter measurement of -24.00DS and an eye axis measurement of 28.43 mm. Orbital CT showed supertemporal dislocation of the posterior portion of the elongated globe out from the muscle cone. Based on these observations, we performed Yokoyama procedure by uniting the muscle bellies of the superior rectus(SR) and lateral rectus (LR) muscles to restoring the dislocated globe back into the muscle cone.

Conclusions When cyclic strabismus is combined with axial high myopia, the Yokoyama procedure was effective and cycles are successfully terminated without overcorrection on no squint days. The purpose of this procedure is to put the dislocated globe back into its muscle cone by uniting the muscle bellies of the superior rectus and lateral rectus.

Keywords Cyclic strabismus, Axial high myopia, Yokayama procedure

Background

Cyclic strabismus is an infrequent ocular motility disorder distinguished by the alternating presence of strabismus and orthotropia. A majority of cyclic strabismus cases occur in children [1] and are idiopathic. It has been reported that adult-onset cyclic strabismus can be associated with central nervous system [2] and peripheral diseases, such as traumatic aphakia [3], optic atrophy [4], strabismus surgery [5, 6], high AC/A ratio [7] and

dysthyroid ophthalmopathy [8], but no case of cyclic strabismus with axial high myopia has been reported. In spite of numerous attempts to explain the pathophysiology of this condition, the exact mechanisms remain unknown. In this study, we present a case of cyclic esohypotropia with axial high myopia who underwent medial rectus (MR) recession and lateral rectus (LR) muscle resection. As the patient's orbital CT showed supertemporal dislocation of the posterior portion of the elongated globe out from the muscle cone, we performed Yokayama procedure on her left eye with good results.

¹Department of Ophthalmology, the Central Hospital of Enshi Tujia and Miao Autonomous Prefecture, Enshi Clinical College of Wuhan University, 445000 Enshi, Hubei Province, China



© The Author(s) 2023. **Open Access** This article is licensed under a Creative Commons Attribution 4.0 International License, which permits use, sharing, adaptation, distribution and reproduction in any medium or format, as long as you give appropriate credit to the original author(s) and the source, provide a link to the Creative Commons licence, and indicate if changes were made. The images or other third party material in this article are included in the article's Creative Commons licence, unless indicated otherwise in a credit line to the material. If material is not included in the article's Creative Commons licence and your intended use is not permitted by statutory regulation or exceeds the permitted use, you will need to obtain permission directly from the copyright holder. To view a copy of this licence, visit http://creativecommons.org/licenses/by/4.0/. The Creative Commons Public Domain Dedication waiver (http://creativecommons.org/publicdomain/zero/1.0/) applies to the data made available in this article, unless otherwise stated in a credit line to the data.

^{*}Correspondence: Xiu-sheng Song aeep993@126.com

Ran et al. BMC Ophthalmology (2023) 23:505 Page 2 of 4

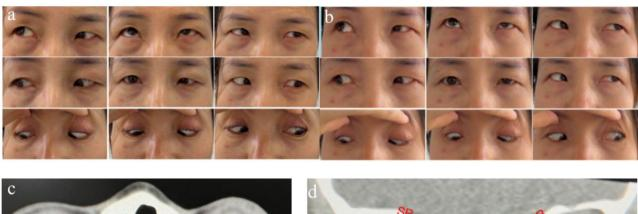

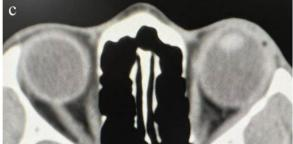

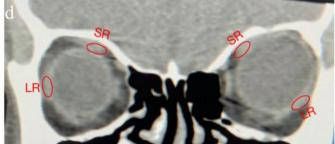

Fig. 1 Patient's photographs on a "bad" day and a "good" day, plus computed tomography (CT)scans. a "Bad" day. The patient manifested a 60 PD esotropia and 30 PD hypotropia in primary position with mild limitation of abduction in her left eye. b Orthotropia on "Good" day. c and d supertemporal dislocation of the posterior portion of the elongated globe out from the muscle cone in her left eye on CT scan

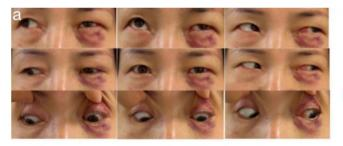



Fig. 2 Clinical photographs and CT scan of the patient showing ocular alignment after surgery. a Orthotropia on the postoperative day 7 b Orbital CT showed dislocated globe back into the muscle cone

Case presentation

A 43-year-old woman presented esohypotropia with axial high mypia in her left eye four years ago ,she underwent medial rectus(MR)muscle recession and lateral rectus (LR)muscle resection on her left eye 2 years ago elsewhere. Twelve months after surgery, she developed recurrence of left eye esohypotropia with a cycle of squinting one day (Fig. 1a) and not squinting the next (Fig. 1b). Her right best-corrected visual acuity was 20/20 with a refractive error of -0.75 diopter sphere/-2.25 diopter cylinder at 117°, Her left best-corrected visual acuity was CF/40 cm with a refractive error of -24.00 diopter sphere/-2.00 diopter cylinder at 115°. Due to myopic maculopathy, her left eye has poor corrected vision. The worth 4-dot test demonstrated left suppression on both squint and nonsquint days. The axial lengths of her right and left globe were 22.35 and 28.37 mm respectively. She exhibited left esotropia of 60 prism diopters (PD) and hypotropia of 30 PD in the primary position with mild limitation of left eye abduction (Fig. 1a). Orbital CT showed supertemporal dislocation of the posterior portion of the elongated globe out from the muscle cone (Fig. 1c and d).

We examined the patient six times over 6 months. Eight months after the onset of the cyclic phase, the patient underwent extraocular muscle surgery based on the full measurement on a squint day. During surgery, the forced duction test (FDT) revealed no restriction in her left eye. We found the distance from the limbus to the insertion of the medial rectus muscle was 10 mm. We performed left medial rectus recessions of 12 mm from the limbus combined with uniting the muscle bellies of the superior rectus(SR) and lateral rectus (LR) muscles to restoring the dislocated globe back into the muscle cone. On the first week postoperative day (Fig. 2a), the patient

Ran et al. BMC Ophthalmology (2023) 23:505 Page 3 of 4

was orthotropia. Orbital CT showed dislocated globe back into the muscle cone(Fig. 2b). At 6 months of post-operative follow-up, no recurrence of esohypotropia was observed.

Discussion

A cyclic strabismus is characterized by periodic alternating strabismus and orthotropia. The most common manifestation is a 48-h cycle consisting of a 24-h period of strabismus followed by a 24-h period of orthotropia. Cycles with 72-h, 96-h and monstrual periods may also occur [9, 10]. Cyclic strabismus is not known to have a mechanism, although biological clocks and diurnal and circadian rhythms may play a role [1, 2, 11]. For cyclic pattern, following theories have been proposed in the literature - aberration of the central nervous system disease [2], peripheral disease such as traumatic aphakia[3], optic atrophy [4], strabismus surgery [5, 6], high AC/A ratio [7] and dysthyroid ophthalmopathy [8]. Children with cyclic strabismus usually begin experiencing it around 3 to 4 years of age without any triggering events. In the strabismus phase, patients have poor stereopsis and suppression. Cyclic strabismus can occur after visual maturity due to conditions disrupting fusion or causing diplopia [4]. In our present case, due to the enlarged left globe herniation through the supertemporal muscle cone associated with axial high myopia, binocular fusion was disrupted, which may have triggered the onset of the cyclic esohypotropia.

There have been reports of high myopic patients developing horizontal and vertical strabismus during adulthood, generally after the third decade. Symptoms range from small-angle esotropia with mild abduction deficit to severe restriction [12, 13]. A variety of surgical procedures are used in traditional surgery, such as tenotomy or recession of the medial rectus muscle, tenotomy of the nasal conjunctiva, regular resections and recessions, and traction sutures [13, 14]. In our present patients, her left eye was esohypotropic with mild abduction deficit, ordinary recession and resection procedure that performed 2 years ago was effective, but it relapsed 12 months later. The axial length (AL) of left globe is 28.43 mm. CT scan showing supertemporal dislocation of the posterior portion of the elongated globe out from the muscle cone. Probable reason for relapse of highly myopic strabismus in our case was the result of redislocation of the globe after temporary placement back within the muscle cone by medial rectus muscle recession and lateral rectus muscle resection.

The most common treatment about cyclic strabismus is extraocular muscle surgery based on the maximal deviation measured on "squint" days. Also reported are botulinum injections [15] and prismatic corrections [16]. In our case, due to supertemporal dislocation of

the posteriormost portion of the globe out of the muscle cone, we performed Yokoyama procedure by uniting the superior and lateral rectus muscles without scleral suture plus medial rectus recession. This procedure was effective and successfully terminates the cycle without overcorrection on no squint days. At 6 months of post-operative follow-up, no recurrence of esohypotropia was observed.

In summary, cyclic strabismus is a rare condition of unknown origin. We first report Yokoyama procedure for cyclic strabismus with axial high myopia, the Yokoyama procedure was effective and successfully terminates the cycle without overcorrection on no squint days. The purpose of this procedure is to put the dislocated globe back into its muscle cone by uniting the muscle bellies of the superior rectus and lateral rectus.

Author contributions

Min Ran drafted the manuscript and performed the literature review. Kun-ming Cui and Yin Li participated in information gathering and editing. Xiu-sheng Song conceived the idea, managed the patient's ophthalmic conditions and supervised writing of this case report. All authors read and approved the final manuscript.

Funding

Enshi Science and Technology Program (D20220052).

Data Availability

All data generated or analyzed during this study are included in this published article.

Declarations

Ethics approval and consent to participate

This research has obtained human research ethic approval from the Ethic Committee of the Central Hospital of Enshi Tujia and Miao Autonomous Prefecture, Enshi Clinical College of Wuhan University(2020-081-001).

Consent for publication

Written informed consent was obtained from the patient for publication of this case report and any accompanying images.

Competing interests

The authors declare no competing interests.

Received: 25 October 2023 / Accepted: 5 December 2023 Published online: 12 December 2023

References

- Parlato CJ, Nelson LB, Harley RD. Cyclic strabismus. Ann Ophthalmol. 1983;15(12):1126-9. PMID: 6660692.
- Pillai P, Dhand UK. Cyclic esotropia with central nervous system disease: report of two cases. J Pediatr Ophthalmol Strabismus. 1987 Sep-Oct;24(5):237 41. https://doi.org/10.3928/0191-3913-19870901-09. PMID: 3691610
- Cole MD, Hay A, Eagling EM. Cyclic esotropia in a patient with unilateral traumatic aphakia: case report. Br J Ophthalmol. 1988;72(4):305–8. https:// doi.org/10.1136/bjo.72.4.305. PMID: 3378029; PMCID: PMC1041439.
- Frenkel RE, Brodsky MC, Spoor TC. Adult-onset cyclic esotropia and optic atrophy. J Clin Neuroophthalmol. 1986;6(1):27–30. PMID: 2939109.
- Bau V, Sievert M, Roggenkämper P, Zierz S. Cyclic vertical deviation after ocular myositis and treatment by recession of the inferior rectus muscle. Graefes

Ran et al. BMC Ophthalmology (2023) 23:505 Page 4 of 4

- Arch Clin Exp Ophthalmol. 2005;243(10):1062–5. https://doi.org/10.1007/s00417-005-1173-2. Epub 2005 Oct 20. PMID: 15906070.
- Ma L, Kong D, Fan Z, Zhao J. Consecutive cyclic esotropia after surgery for intermittent exotropia. Can J Ophthalmol. 2014;49(5):e107-8. https://doi. org/10.1016/j.jcjo.2014.05.012. PMID: 25284108.
- Wang X, Chen B, Liu L. Cyclic esotropia with development of a high accommodative convergence to accommodation ratio after Surgery for intermittent exotropia. Int Ophthalmol. 2017;37(4):1069–72. https://doi.org/10.1007/s10792-016-0354-9. Epub 2016 Sep 15. PMID: 27628586.
- Paik JS, Yang SW, Park SH. A cyclic vertical deviation with dysthyroid ophthalmopathy: a case report. BMC Ophthalmol. 2016;16:119. https://doi. org/10.1186/s12886-016-0300-7. PMID: 27449491; PMCID: PMC4957425.
- Ngo CS, Araya MP, Kraft SP. Cyclic strabismus in adults. J AAPOS. 2015;19(3):279 – 81.e1-2. https://doi.org/10.1016/j.jaapos.2015.01.019. PMID: 26059677.
- Lee JY, Seok S, Oh SY. A case of cyclic esotropia with menstrual cycle. Acta Ophthalmol. 2014;92(3):e246–7. https://doi.org/10.1111/aos.12306. Epub 2013 Nov 13. PMID: 24219019.
- Hutcheson KA, Lambert SR. Cyclic esotropia after a traumatic sixth nerve palsy in a child. J AAPOS. 1998;2(6):376-7. https://doi.org/10.1016/s1091-8531(98)90039-8. PMID: 10532729.
- 12. Kaynak S, Durak I, Ozaksoy D, Canda T. Restrictive myopic myopathy: computed tomography, magnetic resonance imaging, echography,

- and histological findings. Br J Ophthalmol. 1994;78(5):414–5. https://doi.org/10.1136/bjo.78.5.414. PMID: 8025081; PMCID: PMC504801.
- Sturm V, Menke MN, Chaloupka K, Landau K. Surgical treatment of myopic strabismus fixus: a graded approach. Graefes Arch Clin Exp Ophthalmol. 2008;246(9):1323-9. https://doi.org/10.1007/s00417-008-0885-5. Epub 2008 Jul 3. PMID: 18597103.
- Hayashi T, Iwashige H, Maruo T. Clinical features and surgery for acquired progressive esotropia associated with severe myopia. Acta Ophthalmol Scand. 1999;77(1):66–71. https://doi.org/10.1034/j.1600-0420.1999.770115.x. PMID: 10071152
- Jones A, Jain S. Botulinum toxin: a novel treatment for pediatric cyclic esotropia. J AAPOS. 2014;18(6):614–5. https://doi.org/10.1016/j.jaapos.2014.07.155. Epub 2014 Oct 6. PMID: 25300669.
- Voide N, Presset C, Klainguti G, Kaeser PF. Nonsurgical treatment of cyclic esotropia. J AAPOS. 2015;19(2):196–8. https://doi.org/10.1016/j.jaapos.2014.11.008. Epub 2015 Mar 28. PMID: 25828819.

Publisher's Note

Springer Nature remains neutral with regard to jurisdictional claims in published maps and institutional affiliations.