RESEARCH



Characteristics and scoring method of computed tomography in open-globe injuries

Hongling Chen^{1*}, Xuemin Jin³, Zhongqiang Zhou¹, Xianliang Zhang¹, Junjun Han¹ and Ling Wang²

Abstract

Background Open-globe injuries (OGIs) remain the important cause of visual impairment and loss in all ages. Computed Tomography (CT) is a useful and common tool in the evaluation of the injuries of the eyeball. Prognostic value of CT scan in OGIs has been evaluated in many studies. However, there is no published consistent systematic scoring method for CT scan in OGIs. The purpose of this study was to evaluate the CT characteristics of OGIs and build a scoring method according to the CT scans which may aid the clinicians in management of OGIs.

Methods Retrospective chart review of inpatients with clinical diagnosis of OGIs between 2017 and 2021 at Department of Ophthalmology, Henan Eye Institute, Henan Eye Hospital, Henan provincial People's Hospital (Zhengzhou, China).

Results There were 1120 eyes from 1117 patients included in our study. The mean age was 35.7 ± 21.9 years with the range from 1 to 91 years. Significant male predominance was noted (889, 79.6%). CT scans of the OGIs were evaluated. Abnormality of anterior segment, posterior segment, and globe contour and volume were graded respectively. The most serious abnormality of anterior segment, posterior segment, and globe contour and volume were graded respectively. The most serious abnormality of anterior segment, posterior segment, and globe contour and volume were grade 3, 4 and 3 respectively and score 3, 4 and 3 respectively. Score of the CT scans of an open-injured globe ranged from 0 to 10. The correlation coefficient between the score and wound length was 0.798. The correlation coefficient between the score, 70 eyes (89.7%) gained final visual acuity of 0.3 or better. In 31 eyes with 10 score, 20 eyes (64.5%) underwent evisceration of the eye globe and 10 eyes got visual acuity of no light perception and 1 eye lost to follow-up.

Conclusions CT scans is a useful tool in evaluating the severity of an open-injured globe. Scoring of the CT scans of an open-injured globe is a meaningful attempt and it may provide useful prognostic information regarding the outcome of an open-injured globe.

Keywords Computed tomography, Open-globe injuries, Score

*Correspondence: Hongling Chen 389221922@qq.com Full list of author information is available at the end of the article



© The Author(s) 2023. **Open Access** This article is licensed under a Creative Commons Attribution 4.0 International License, which permits use, sharing, adaptation, distribution and reproduction in any medium or format, as long as you give appropriate credit to the original author(s) and the source, provide a link to the Creative Commons licence, and indicate if changes were made. The images or other third party material in this article are included in the article's Creative Commons licence, unless indicated otherwise in a credit line to the material. If material is not included in the article's Creative Commons licence and your intended use is not permitted by statutory regulation or exceeds the permitted use, you will need to obtain permission directly from the copyright holder. To view a copy of this licence, visit http://creativecommons.gn/licenses/by/4.0/. The Creative Commons Public Domain Dedication waiver (http://creativecommons.gn/licenses/by/4.0/. The Creative Commons Public Domain and redit line to the data.

Background

Open-globe injuries (OGIs) refer to full-thickness injuries of the eyewall (cornea and/or the sclera) [1]. OGIs remain the important cause of visual impairment and loss in all ages. Although some cases of OGIs result in significant recovery, severe OGIs can lead to complete loss of ocular architecture and visual potential, requiring evisceration or enucleation of the eye [2-4]. In our previous study, 53 eyes (8.5%) with severe OGIs were eviscerated at primary management, 137 eyes (21.9%) were eviscerated finally after once or more surgeries [3]. So it is meaningful to evaluate the severity of an open-globe injury eye before planning the surgical exploration and communicate with patients. However, comprehensive ophthalmologic assessment for an injured eye is challenging due to periorbital soft-tissue swelling, poor patient cooperation and altered mental status due to concomitant head trauma or the uses of mind-altering mediations. Subjecting patients with globe rupture to an aggressive ophthalmologic examination can even worsen the initial injury [5].

Computed Tomography (CT) is the gold standard for orbital trauma assessment. CT allows the visualization of the ocular globe content and structures [6]. Orbital CT scan could provide valuable information on the integrity of the globe and intraocular structures [7]. Although CT scan is necessary to identify fractures and IOFB, thorough eye examination is of utmost importance.

The purpose of our study was to evaluate the CT characteristics of OGIs patients and tentatively develop a score method according to the CT scans which may aid the clinicians in management of OGIs.

Methods

Participant selection and recruitment

We retrospectively chart reviewed all the patients diagnosed and treated at Department of Ophthalmology, Henan Eye Institute, Henan Eye Hospital, Henan provincial People's Hospital (Zhengzhou, China) between January 1, 2017 and December 31, 2021. Inclusion criteria included clinically diagnosed untreated open-globe injury eyes, eyes with CT scans performed at Henan provincial People's Hospital. Exclusion criteria included eyes with intraocular foreign body (IOFB), eyes had been treated at other hospital, eyes without CT scans or eyes with CT scans performed at other hospital.

Initial ophthalmology consultation notes, hospital records, details of the primary, subsequent surgical interventions, and outpatient follow-up records were reviewed. Demographics, including age and gender, wound characteristics (i.e., mechanism, causes, wound size, and locations), and visual acuity (VA) (presenting and final VA) were collected. The final VA was defined as the VA at the end of the follow-up (over 6 months).

CT scoring

CT scans were evaluated by one experienced radiologist (Wang L) and one experienced ophthalmologist (Chen H). CT scoring standard was based upon 3 aspects of the eyeball: anterior segment (A), posterior segment (P), and globe contour and volume (G) (Table 1).

Normal CT imaging was recorded as A0P0G0 and score 0.

CT imaging with subtle changes of anterior segment (such as alteration or asymmetry in the anterior chamber (AC) depth, abnormal density within the AC, hypoattenuating lens), normal posterior segment and normal globe contour and volume was recorded as A1P0G0 (Fig. 1 A) and score 1.

CT imaging with moderate structural disorder of anterior segment (such as air bubbles, obvious alteration or asymmetry in the AC depth, abnormal density within the AC, and lens subluxation), moderate changes (such as air bubbles, increased attenuation with 1/3 to 4/5 of the posterior segment) of posterior segment and normal globe contour and volume was recorded as A2P2G0 (Fig. 1 B) and score 4.

CT imaging with severe structural disorder of anterior segment (such as flat AC, contour deformity, lens be absent or displaced), subtle changes of the posterior segment (such as air bubbles, spot or sheet increased attenuation less than 1/3 of the posterior segment) and moderate changes of the globe contour and volume (moderated changes of globe contour irregularity, globe volume shrunk to 1/3 to 4/5 of normal) was recorded as A3P1G2 (Fig. 1 C) and score 6.

CT imaging with severe structural disorder of anterior segment, homogenous attenuation with 4/5 or more of the posterior segment and subtle globe contour irregularity, globe volume shrunk to 4/5 or more of normal was recorded as A3P3G1 (Fig. 1 D) and score 7.

CT imaging of the most severe injury was recorded as A3P4G3 (Fig. 1 E) and score 10.

Visual acuity (VA) score

Visual acuity was documented according to standard visual acuity chart (decimals). In order to make statistics convenient, we converted VA to score 0 to 10 (Table 2). For example, VA of no light perception (NLP) score 0, light perception (LP) score 1, hand motion (HM) score 2, counting finger (CF) score 3, and so on. VA of 1.0 or better score 10.

Score	Score Anterior Segment (A)	Posterior Segment (P)	Globe Contour and Volume (G)
0	Negative finding on CT scans	Negative finding on CT scans	Negative finding on CT scans
-	Subtle changes such as alteration or asymmetry in the AC depth, abnormal density within the AC, hypoattenuating lens.	Subtle changes such as air bubbles, spot or sheet increased attenuation less than 1/3 of the posterior segment.	Subtle globe contour irregularity, globe volume shrunk to 4/5 or more of normal.
7	Moderate structural disorder such as air bubbles, obvious alteration or asymmetry in the AC depth, abnormal density within the AC, and lens subluxation.	Moderate changes such as air bubbles, increased attenuation Moderate globe contour irregularity, globe volume shrunk with 1/3 to 4/5 of normal. to 1/3 to 4/5 of normal.	Moderate globe contour irregularity, globe volume shrunk to 1/3 to 4/5 of normal.
m	Severe structural disorder such as flat AC, contour deformity, lens be absent or displaced.	Homogenous attenuation with 4/5 or more of the posterior segment.	Globe contour be deformed, globe volume shrunk to 1/3 or less of normal.
4		Structures in mess, heterogenous dense attenuation with the whole posterior segment.	

al features
logica
diol
to
is according to rad
l scan
Ú
for
dard
stan
Scoring stan

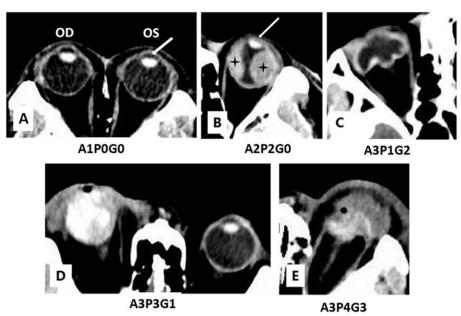

Fig. 1 A Left open-globe injury after being hit in the left eye with a sheet metal. It was a 6 mm area 1 wound. Axial CT scan of the eyes shows relative shallow anterior chamber depth (arrow) of the left globe compared to that of the right eye. **B** Left open-globe injury after being hit in the left eye with metal block. It found to be a 20 mm wound involving area 1 and 2 during suture surgery. Axial CT scan of the eyes shows relative shallow anterior chamber depth of the left globe compared to that of the right eye. The patient was lost follow-up. **C** Right open-globe injury after being hit is were absent during suture surgery. Volume of the globe reduced to about half of normal. Fortunately, there was not massive hemarrhage in the vitreous chamber. After suture surgery, the final visual acuity achieved 0.1 and no further surgery was carried out during over 3 years of follow-up. **D** Right open-globe injury after being hit in the right eye by an exploding glass bottle. Axial CT scan of the eyes shows the globe is full of massive hemarrhage. It found to be a 25 mm wound involving area 1, 2 and 3 during suture surgery. After suture surgery, the injured eye became phthisical eventually during follow-up. **E** Left open-globe injury after being hit by exploding fireworks. It found to be a 35 mm wound involving area 1, 2 and 3 during suture surgery. Forty five days later, the injured eye was eviscerated

Table 2	VA	scoring,	distribution	of	initial	and	final	VA	in	this
study										

Score	VA	Initial		Final	
		n	%	n	%
0	NLP	307	27.4	221	19.7
1	LP	245	21.9	28	2.5
2	HM	204	18.2	82	7.3
3	CF	104	9.3	70	6.3
4	(CF-0.1)	53	4.7	63	5.6
5	[0.1-0.2]	60	5.4	129	11.5
6	[0.25-0.3]	20	1.8	47	4.2
7	[0.4–0.5]	27	2.4	72	6.4
8	[0.6–0.7]	3	0.3	66	5.9
9	[0.8–0.9]	4	0.4	70	6.3
10	≥1.0	4	0.4	101	9
	unable to test VA	89	8	28	2.5
	Lost to follow-up			143	12.8
Total		1120	100	1120	100

Statistical analysis

Statistical analysis was performed with SPSS v.19.0 software (SPSS, Inc., Chicago, IL, USA).

Ethics approval for the study was granted by Henan Eye Institute, Henan Eye Hospital, Henan provincial People's Hospital Human Research Ethics Committee. Ethics approval number is HNEEC-2023 (09). The study adhered to the tenets of the Declaration of Helsinki.

Results

A total number of 1117 patients (1120 eyes) were included in the study. Significant male predominance was noted (889, 79.6%). Among unilateral injuries, no significant difference was observed between the affected eyes (right eye 50.5% vs. left eye 49.2%), 0.3% of all cases were bilateral. The mean age was 35.7 ± 21.9 years with the range from 1 to 91 years. Of the 1120 eyes, 671 (59.9%) were diagnosed with penetration, 447 (39.9%) were rupture, and 2 eyes (0.2%) were perforation. Nail/ wire accounted for 14.7% followed by Wood/branch/

Cause	n	%
Nail, wire	164	14.7
Wood, branch, bamboo	115	10.3
Traffic accident	104	9.3
Fall, tumble	100	9.0
Scissors, knife	84	7.5
Metal fragments, Metal block, sheet metal	62	5.6
Metal bar/tube	49	4.4
Fireworks, firecrackers	45	4.0
Emery cutter, grinding wheel, electric saw	45	4.0
Stationery	44	3.9
Glass	42	3.8
Violence	29	2.6
Toys	28	2.5
Flying stone	25	2.2
Lighter, bottle, bulb explosion	12	1.1
Plastic pipe/block/sheet	11	1.0
Tool	8	0.7
Cup	6	0.5
Finger, nail	5	0.5
Elbow	5	0.5
Bird, cock	5	0.5
Spring	3	0.3
Toy bullet	2	0.2
Battery explosion	2	0.2
Goats attack	2	0.2
Straw	2	0.2
High pressure pipe	2	0.2
Tyre explosion	1	0.1
Cellphone	1	0.1
Crab	1	0.1
Knee	1	0.1
Remote control	1	0.1
Water pump explosion	1	0.1
Others and unknown	110	9.8
Total	1117	100

bamboo (10.3%), traffic accident (9.3%) and fall/tumble (9.0%) of all the OGIs (Table 3).

Of all the OGIs, 61 eyes developed post-traumatic endophthalmitis and 3 eyes sympathetic ophthalmia.

The correlation coefficient between CT score and wound size was 0.798. Mean wound size of 0 and 10 CT score groups was 4.95 ± 2.04 mm and 27.71 ± 7.99 mm respectively (Table 4).

Endophthalmitis happened most frequently (12.2%) in 1 CT score group with the wound size of 5.81 ± 3.19 mm.

The correlation coefficient between CT score and final VA (except eyes with endophthalmitis) was 0.799. The

mean final VA score of 0 CT score eye was 8.55 ± 1.78 (0.6–0.9), and the mean final VA score of 10 CT score eye was 0.10 ± 0.40 (NLP-LP). In 78 eyes (except endophthalmitis, unable to test VA, and Lost to follow-up) with 0 CT score, 70 eyes (89.7%) gained final visual acuity of 0.3 or better, and in 31 eyes with 10 CT score, 20 eyes (64.5%) underwent evisceration of the eye globe and 8 eyes got visual acuity of NLP, 2 eyes unable to test VA and 1 eye lost to follow-up (Table 4).

Discussion

Orbital CT features of OGIs have been reported previously in many studies [8–13]. Its diagnostic values have been study in previous studies too [8, 14–17]. Some studies found that CT is not sensitive enough to be solely relied upon for diagnosis of all open globe injuries [8, 14]. CT findings only complement clinical findings, increasing the clinician's overall ability to make an accurate diagnosis [8]. Pikkel et al. [18] described three patients with severe ocular trauma resulting in ocular perforation, in whom CT, performed prior to thorough ocular examination, showed no sign of perforation. In the present study, 9.9% eyes score 0 which mean negative finding on CT scans. So there is no replacement for a thorough clinical examination mainly in trauma cases.

Apart from its limitations in diagnosis of some openglobe injuries, CT is a useful tool in the evaluation of the injuries of the eyeball. Prognostic value of CT scan in OGIs has been evaluated in many studies [5, 19, 20]. CT imaging is invaluable to be able to make a relatively confident prediction of clinical findings and decide upon the necessity for acute ophthalmic surgical intervention [20]. With the help of CT and preoperative clinical data, radiologist can predict visual acuity after open globe injury [5].

In fact, both radiologist and ophthalmologist should be prepared to rapidly recognize the severity of the injuries according to the CT imaging. Building a score system of the CT imaging that can briefly demonstrate the characteristic and severity of the injury is very necessary.

However, we did not find similar score system in published literatures. So we evaluated the orbital CT scans of 1120 eyes with OGIs, and tentatively built a score system of the CT imaging regard to the abnormalities of the contents and integrity of the globe. This score system include three aspects s of the eyeball: anterior segment (A), posterior segment (P), and globe contour and volume (G) (Table 1). For example, normal CT imaging was recorded as A0P0G0 and score 0; CT imaging of the most severe injury was recorded as A3P4G3 and score 10.

CT imaging with 0 score usually means better results (89.7% eyes gained VA OF 0.3 or better) and CT imaging with 10 score usually means very bad results (64.5%

CT score	eyes	eyes wound size (mm)	Evisceration	ration	Endop	Endophthalmitis	Eyes underwent vitrectomy	lerwent ny	Penetration/ Perforation	ation/ ition	Rupture	ıre	Mean	Mean final VA ^a	VA of	VA of NLP ^a	≥0.3 ^a	
			<u>ح</u>	%		%	n	%	Ē	%	Ē	%	5	VA Score	ء	%	5	%
0	111	4.95 ± 2.04	0	0	5	4.5	5(3)	4.5	106	95.5	5	4.5	78	8.55 ± 1.78	0	0	70	89.7
,	303	5.81 ± 3.19	2 ^b	0.7	37	12.2	49(26)	16.2	286	94.4	17	5.6	214	7.34 ± 2.27		0.5	155	72.4
2	170	7.95 ± 3.90	0	0	13	7.7	51(12)	30.0	132	77.7	38	22.3	135	5.87 ± 2.48	ŝ	2.2	71	52.6
c	103	10.45 ± 4.02	c	2.9	ŝ	2.9	35(3)	34.0	69	67	34	33	77	4.64 ± 2.37	5	6.5	19	24.7
4	80	13.48 ± 5.19	-	1.3	2	2.5	52(2)	65.0	33	41.3	47	58.7	68	3.90 ± 2.07	2	2.9	1	16.2
5	87	15.94 ± 5.80	9	6.9	, -	1.2	46(1)	52.9	17	19.5	70	80.5	79	2.38 ± 2.16	25	31.7	7	8.9
9	92	18.87 ± 8.42	21	22.8	0	0	43	46.7	12	13	80	87	79	1.16±1.64	45	57	0	0
7	70	20.83 ± 6.91	17	24.3	0	0	34	48.6	10	14.3	60	85.7	65	0.60 ± 1.16	46	70.8	. 	1.5
00	34	23.77 ± 7.72	14	41.2	0	0	12	35.3	c	8.8	31	91.2	32	0.25 ± 0.67	28	87.5	0	0
6	39	25.28 ± 7.14	16	41.0	0	0	15	38.5	m	7.7	36	92.3	37	0.35 ± 0.75	30	81.1	0	0
10	31	27.71 ± 7.99	20	64.5	0	0	5	16.1	m	9.7	28	90.3	30	0.10 ± 0.40	28	93.3	0	0
total	1120		100		61		347(47)		674		446		894		213		334	
^a Except enc	lophthalm	a Except endophthalmitis, unable to test VA, and Lost to follow-up, ^t	l Lost to fc	illow-up, ^b B	oth eyes we	$^{\mathrm{b}}$ Both eyes were endophthalmitis, $^{\mathrm{c}}$ The number in brackets indicated eyes with endophthalmitis	nitis, ^c The nur	mber in br	ackets ind	icated eyes	with endo	phthalm	itis					

able 4 Wounds size, managements, and outcomes with different CT scores	Endophthalmitis
and outcomes	Evisceration
size, managements,	wound size (mm)
Wounds	eyes
Table 4	CT score

eyes got eviscerated and almost all the rest eyes got VA of NLP during follow-up).

In fact, for 10 CT score eyes, the best management of the first surgery was evisceration. However, most patients in our hospital strongly disagreed to perform eye removal surgery at first management.

Low CT score means small wound size and high possibility of penetration or perforation with the outside-in mechanism which increased the possibility of endophthalmitis. CT imaging with 0 score usually means self-sealing wounds and relatively low risk of endophthalmitis (4.5%). On the other side, CT imaging with 1 score usually means open wounds and highest risk of endophthalmitis (12.2%).

The most important characteristic of this score system (APG) is that it can briefly and clearly manifest the involved part (anterior segment, posterior segment), globe contour and volume of the eyeball. The involvement of the posterior segment is bad prognosis predictors. So this APG CT score system can helps clinicians to make a rational choice of surgical interventions and makes the communication between ophthalmologists, ophthalmologist and patient, ophthalmologist and radiologist very convenient.

This APG CT score system is far from perfect. One of the defects of this CT score system is that the CT score was evaluated by human (radiologist and ophthalmologist), so bias was unavoidable. Recent study of Liu et al. brings inspiration for us, in which an active shape model (ASM) segmentation (vitreous cavity, lens, sclera, AC, and cornea) [9]. Intelligent quantitative CT score method deserves further study.

Another limitation of this study is inherent to the retrospective nature of the study design. Additionally, we excluded patients with IOFB, which their enrollment would have increased the uncertainty of the results of the globe. This study was the first attempt about scoring of CT in OGIs. IOFB is an ophthalmic true emergency, needing immediate surgical treatment. However, even with immediate appropriate management, IOFB complications can lead to severe visual impairment or blindness. In the future study, we would like to analyze the characteristics and scoring of CT in IOFB independently.

In proposing a scoring method, it should be as simple as possible. This study might be a basis for such scoring method. In the future, we would devote to simplify it and carry out prospective studies on the intelligent quantitative CT score system.

Conclusions

CT scans is a useful tool in evaluating the severity of an open-injured globe. Scoring of the CT scans of an openinjured globe is a meaningful attempt and it may provide useful prognostic information regarding the outcome of an open-injured globe. It is worth our further study.

Abbreviations

- CT Computed tomography
- OGIs Open-globe injuries
- VA Visual acuity IOFB Intraocular fo
- IOFB Intraocular foreign body AC Anterior chamber
- AC Anterior chamber NLP No light perception
- LP Light perception
- HM Hand motion
- CF Counting finger.
- Acknowledgements

Not Applicable.

Authors' contributions

HC, XJ conceived and designed the study. ZZ, XZ, JH participated in information gathering. LW interpreted the results of computed tomography. HC editing, analyzed and interpreted all the data. HC wrote the first draft of manuscript. Other authors reviewed and edited the manuscript. HC reviewed and approved the final the version published. All authors read and approved the final manuscript.

Fundina

No funding.

Availability of data and materials

The datasets used and analyzed during the current study are available from corresponding author upon reasonable request.

Declarations

Ethics approval and consent to participate

Ethics approval for the study was granted by Henan Eye Institute, Henan Eye Hospital, Henan provincial People's Hospital Human Research Ethics Committee. Ethics approval number is HNEEC-2023 (09). The study adhered to the tenets of the Declaration of Helsinki. All participants signed informed consent to enroll this study.

Consent for publication

Not applicable.

Competing interests

The authors declare no competing interests.

Author details

¹Department of Ophthalmology, Henan Eye Institute, Henan Eye Hospital, Henan Provincial People's Hospital, People's Hospital of Zhengzhou University, Zhengzhou, China. ²Department of Medical Imaging, Henan Provincial People's Hospital, People's Hospital of Zhengzhou University, Zhengzhou, China. ³Department of Ophthalmology, The First Affiliated Hospital of Zhengzhou University, Zhengzhou, China.

Received: 30 May 2023 Accepted: 13 December 2023 Published online: 02 January 2024

References

- 1. Kuhn F, Morris R, Witherspoon CD, et al. The Birmingham eye trauma terminology system (BETT). J Fr Ophtalmol. 2004;27:206–10.
- Zheng C, Wu AY. Enucleation versus evisceration in ocular trauma: a retrospective review and study of current literature. Orbit. 2013;32:356–61.
- Chen H, Han J, Zhang X, et al. Clinical analysis of adult severe open-globe injuries in Central China. Front Med (Lausanne). 2021;8:755158.
- 4. Chen H, Zhang X, Han J, et al. Pediatric Open Globe Injury in Central China. Front Med (Lausanne). 2022;24(8):762477.
- Bodanapally UK, Addis H, Dreizin D, et al. Prognostic Predictors of Visual Outcome in Open Globe Injury: Emphasis on Facial CT Findings. AJNR Am J Neuroradiol. 2017;38:1013–8.
- Cellina M, Cè M, Marziali S, et al. Computed tomography in traumatic orbital emergencies: a pictorial essay-imaging findings, tips, and report flowchart. Insights Imag. 2022;13:4.

- Arabi A, Shahraki T, Nezam-Slami R, et al. Axial or coronal CT scan; which is accurate in detection of open globe injury? Injury. 2021;52:2611–5.
- Joseph DP, Pieramici DJ, Beauchamp NJ Jr. Computed tomography in the diagnosis and prognosis of open-globe injuries. Ophthalmol. 2000;107:1899–906.
- 9. Ota LY, M Han R, et al. Active shape model registration of ocular structures in computed tomography images. Phys Med Biol. 2022;67(22).
- Ibanez L, Navallas M, Caceres IA d, et al. CT features of posttraumatic visual loss. AJR Am J Roentgenol. 2021;217:469–79.
- 11. Gad K, Singman EL, Nadgir RN, et al. CT in the evaluation of acute injuries of the anterior eye segment. AJR Am J Roentgenol. 2017;209:1353–9.
- 12. Yuan WH, Hsu HC, Cheng HC, et al. CT of globe rupture: analysis and frequency of findings. AJR Am J Roentgenol. 2014;202:1100–7.
- Abrames E, Folio L. CT severity spectrum of penetrating eye injuries from blasts. Mil Med. 2012;177:169–73.
- Crowell EL, Koduri VA, Supsupin EP, et al. Accuracy of computed tomography imaging criteria in the diagnosis of adult open globe injuries by neuroradiology and ophthalmology. Acad Emerg Med. 2017;24:1072–9.
- Arey ML, Mootha W, Whittemore AR, Blomquist PH, et al. Computed tomography in the diagnosis of occult open-globe injuries. Ophthalmol. 2007;114:1448–52.
- Kim SY, Lee JH, Lee YJ, et al. Diagnostic value of the anterior chamber depth of a globe on CT for detecting open-globe injury. Eur Radiol. 2010;20:1079–84.
- Dikci S, Yıldırım İO, Fırat M, et al. Computed tomography diagnostic abilities for open-globe injuries in pediatric versus adult patients. Pediatr Emerg Care. 2021;37:e100–4.
- Pikkel J, Beiran I, Ophir A, et al. Computed tomography: not an ophthalmic polygraph. Isr Med Assoc J. 2004;6(1):63.
- 19. Allon G, Beiran I, Seider N, et al. The role of computed tomography in the immediate workup of open globe injury. Eur J Ophthalmol. 2016;26:503–4.
- Chaudhary R, Upendran M, Campion N, et al. The role of computerised tomography in predicting visual outcome in ocular trauma patients. Eye (Lond). 2015;29:867–71.

Publisher's Note

Springer Nature remains neutral with regard to jurisdictional claims in published maps and institutional affiliations.

Ready to submit your research? Choose BMC and benefit from:

- fast, convenient online submission
- thorough peer review by experienced researchers in your field
- rapid publication on acceptance
- support for research data, including large and complex data types
- gold Open Access which fosters wider collaboration and increased citations
- maximum visibility for your research: over 100M website views per year

At BMC, research is always in progress.

Learn more biomedcentral.com/submissions

